April 3, 2008

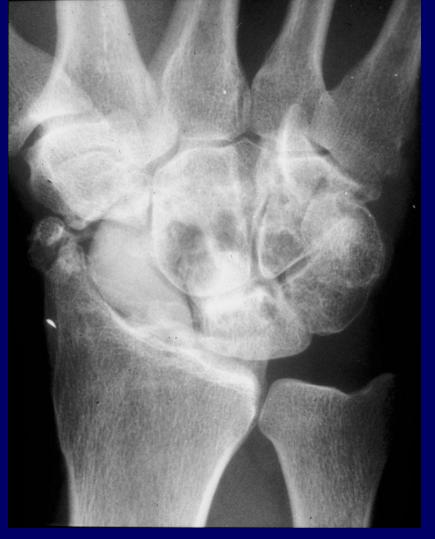

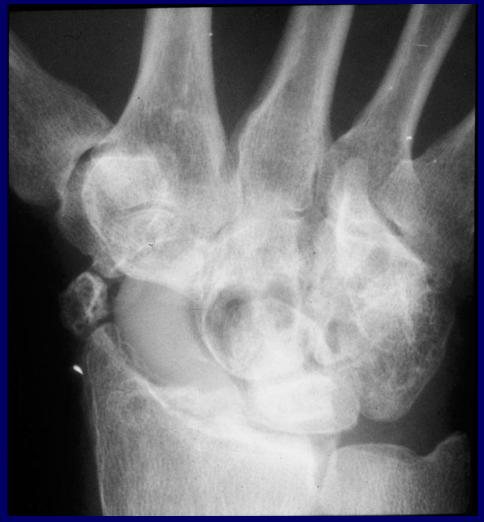

SILASTIC SYNOVITIS

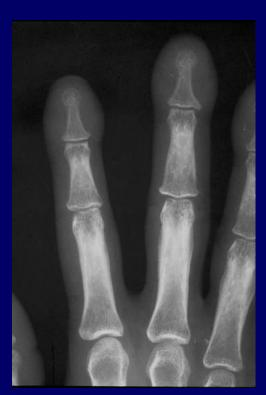

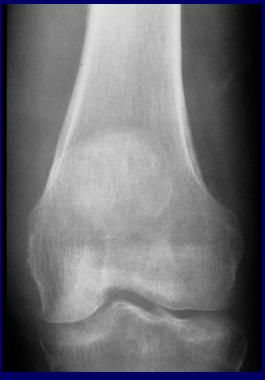

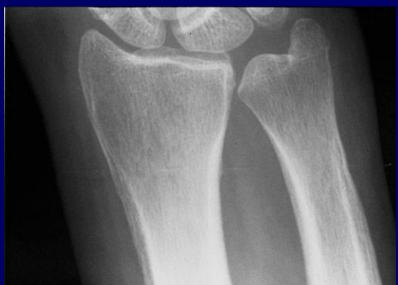

HYPERTROPHIC OSTEOARTHROPATHY

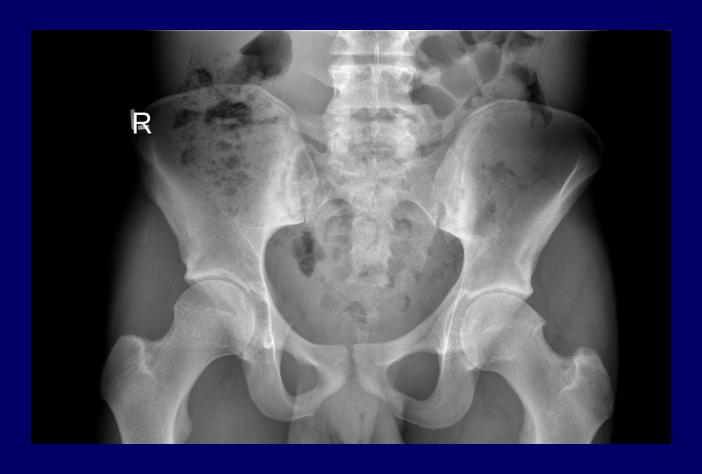

**Ankylosing Spondylitis** 

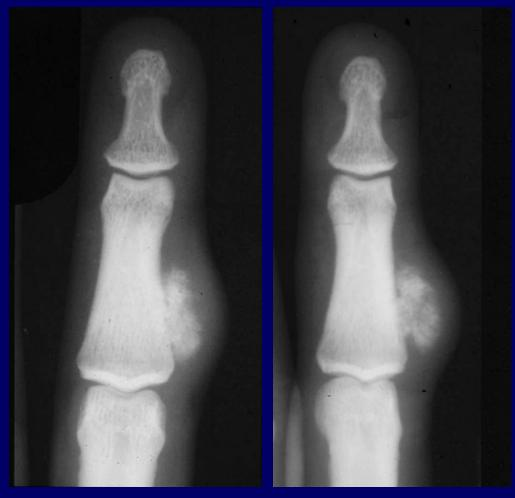

FLORID REACTIVE PERIOSTITIS

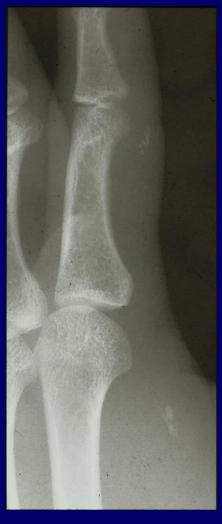

LOA LOA (AFRICAN EYE WORM)

History: 52 year old female who noticed a non-painful lump over medial aspect of the left sternoclavicular joint.

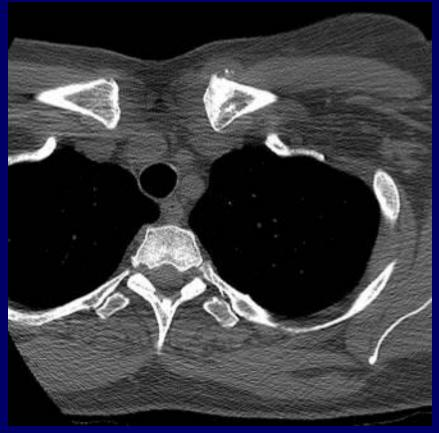

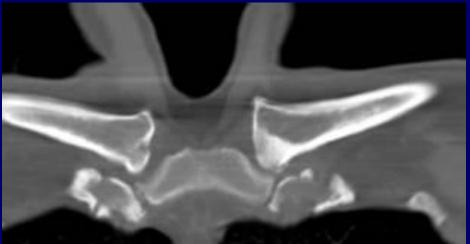

**Condensing Osteitis** 

36 y.o. female with right knee pain for 1 month began since squatting. No trauma/injury.

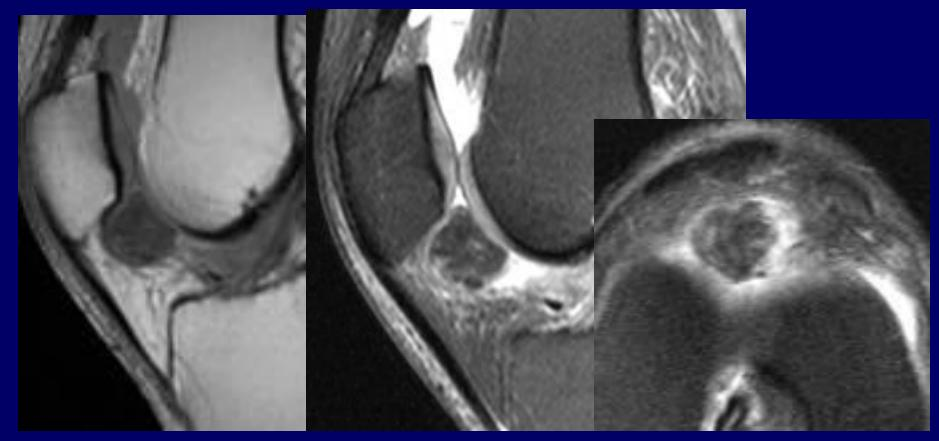

**Localized Nodular Synovitis** 

#### Patient with chronic ACL tear

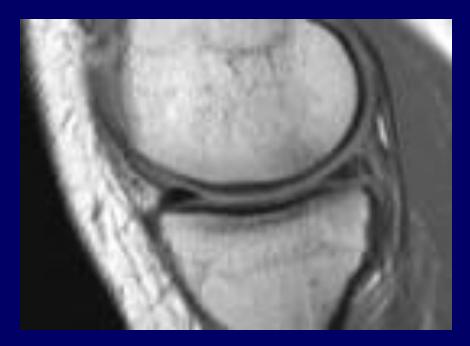

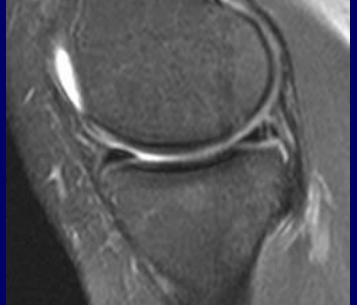

Ramp Meniscal Tear

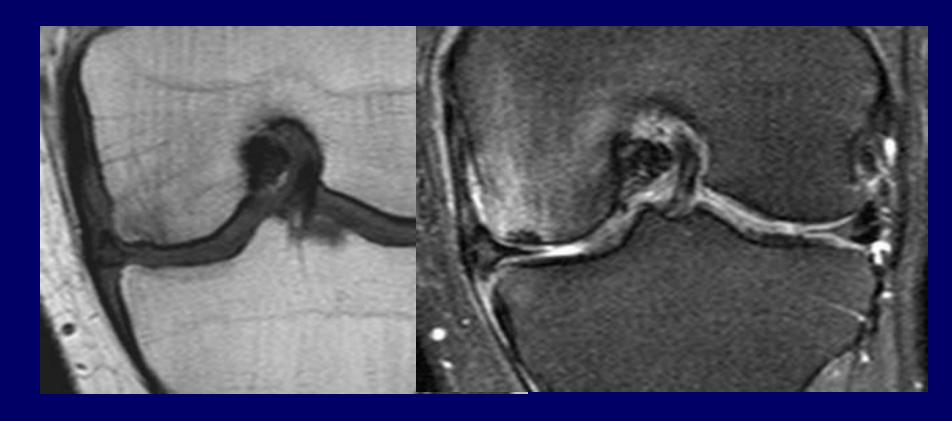

SONK

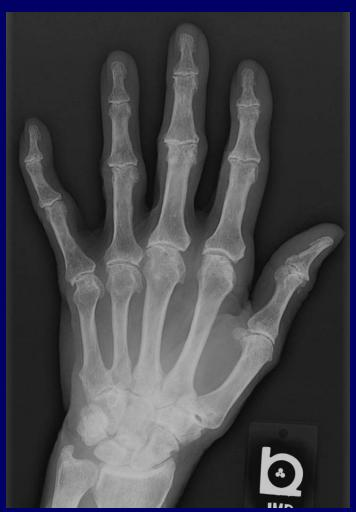

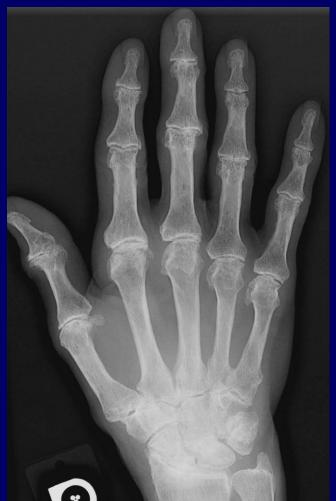

**HEMOCHROMATOSIS** 

# 67 year old female with h/o resection right gluteal mass with radiation

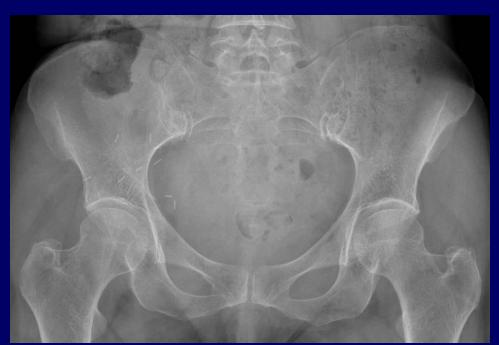

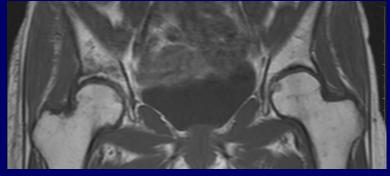

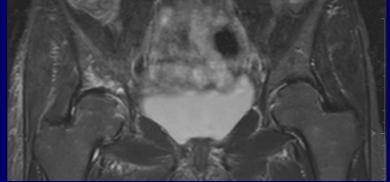

**Insufficiency Fracture** 

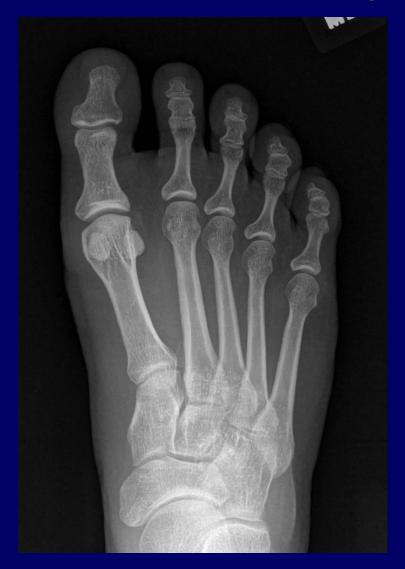

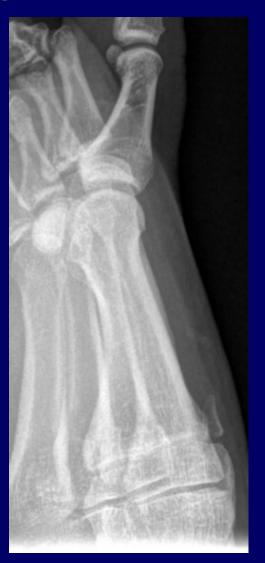

Os Intermetarseum

67 year old female with h/o resection right gluteal mass with radiation

Radiographs 7 months apart

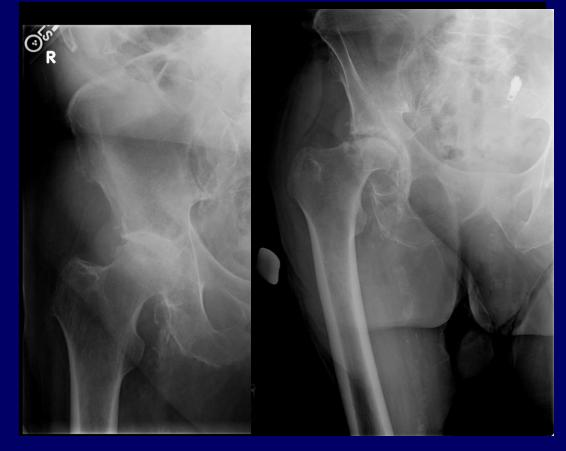

Rapidly Destructive Hip Disease

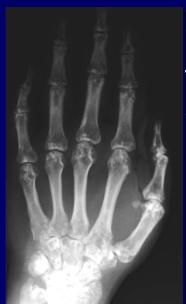

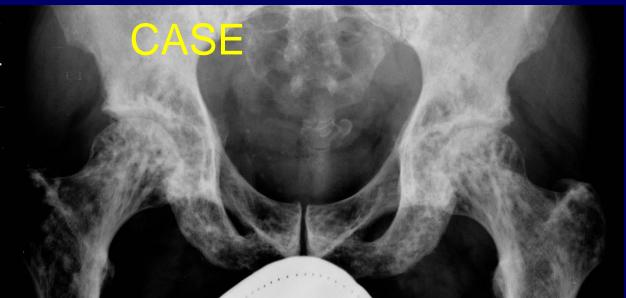

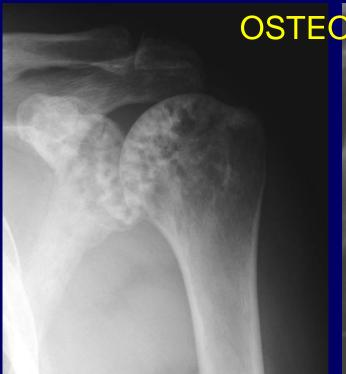

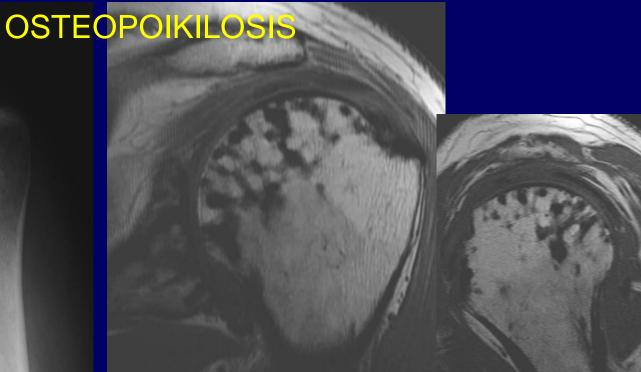

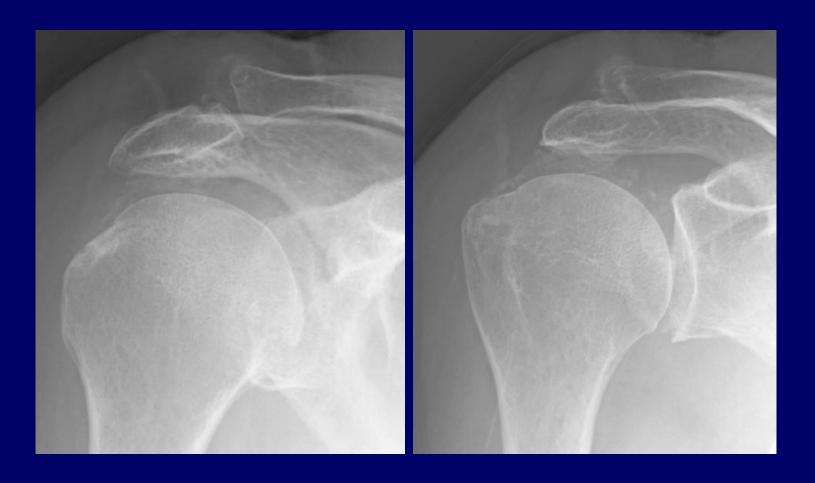

**CPPD Crystal Disease** 

# 8 yo girl fell 2 ft from bed, knee hit chin, and neck snapped back!

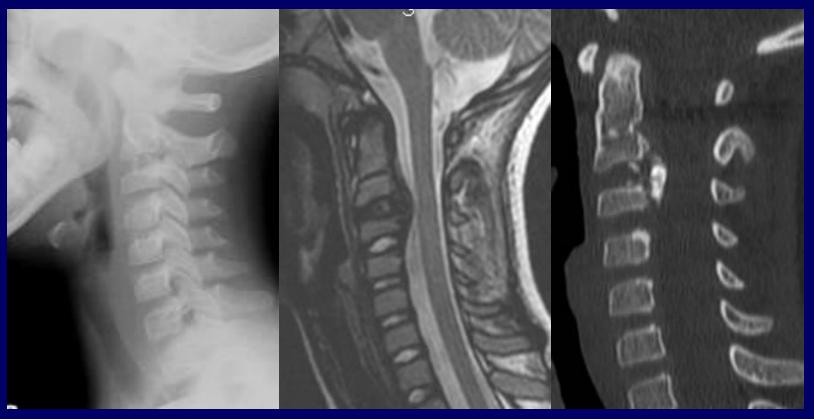

**Idiopathic Calcific Discitis** 

#### **Another Example**

A five-year-old boy with neck pain, torticollis, and arm pain.

There had been numbness radiating down the forearm into the thumb, index, and long fingers. Computed tomography and MRI revealed a calcified disc herniated into the spinal canal with canal compromise of 60%.



