January 31, 2008

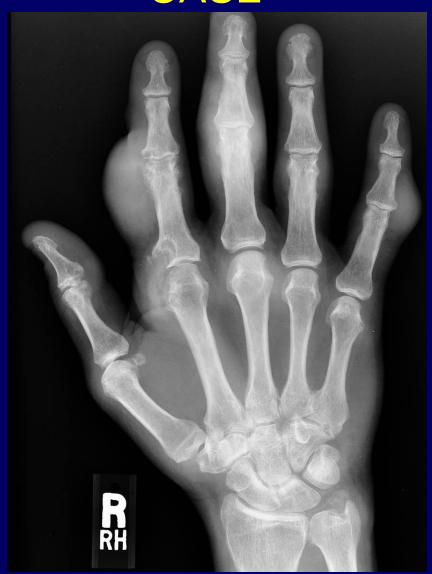

GOUT with CPPD

Coming down from jump, fell off of board. Foot strapped to board, it went one way – he went the other. Twisted, strained inside of knee, anteromedial pain – pain increases with valgus stress

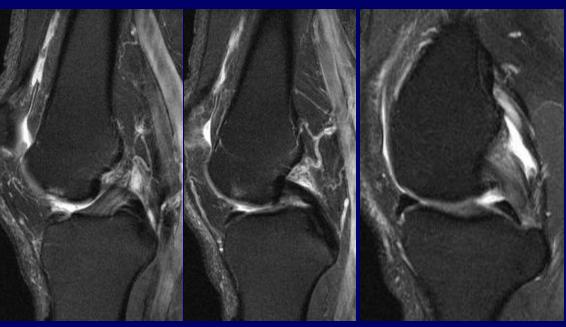

PARTIAL TEAR, PCL

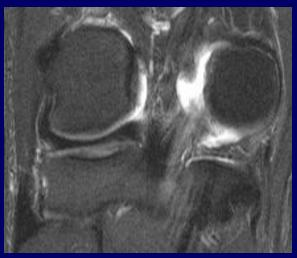

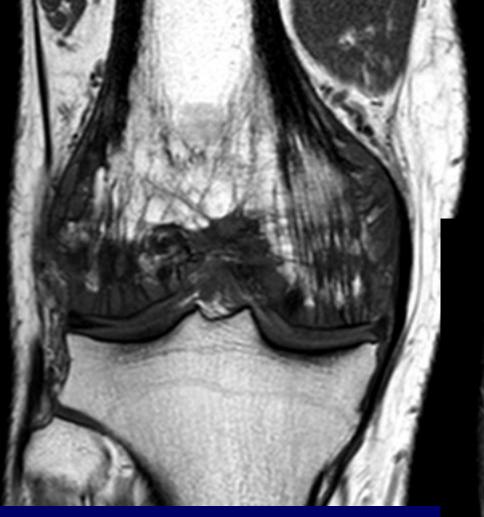

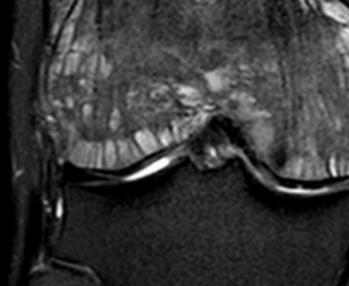

Paget Disease

THK: 3

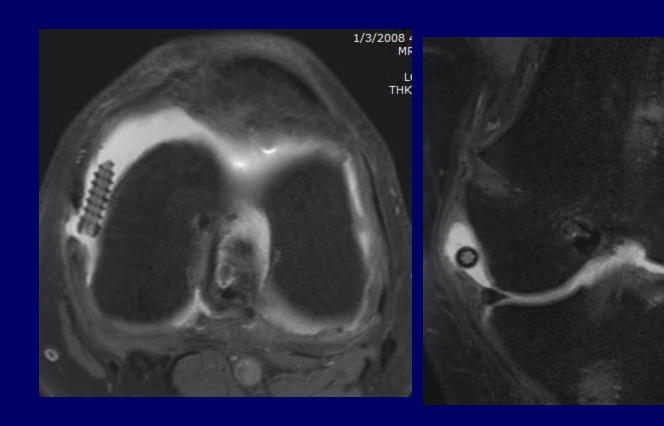

Loose Interference Screw

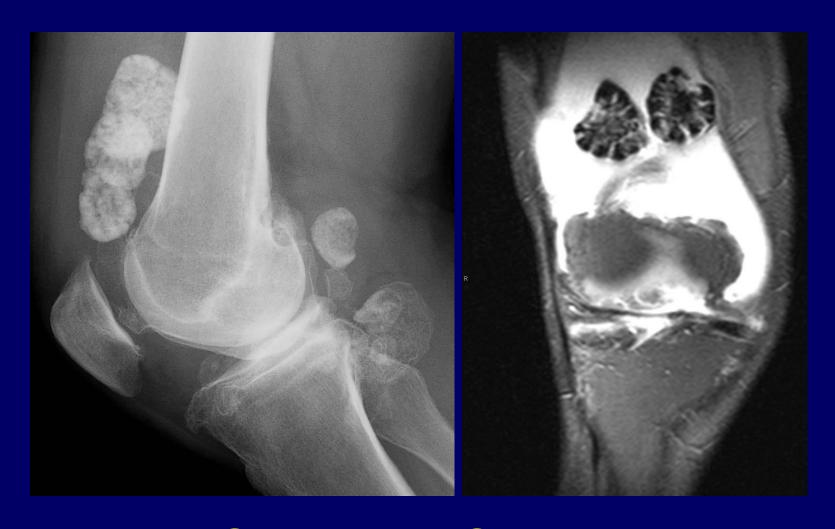

Secondary Synovial Osteochondromatosis

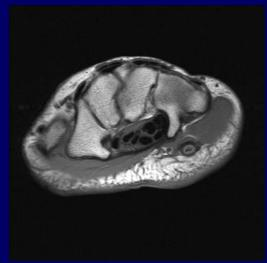

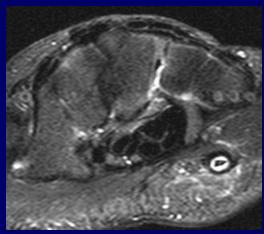

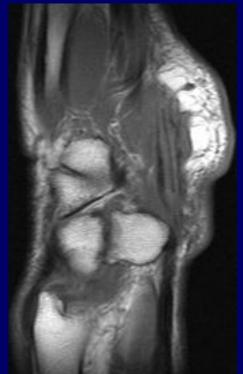

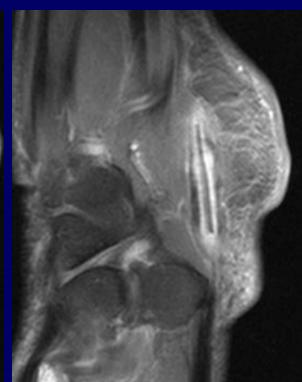

Foreign Body: Glass

CASE 12 year old ballet dancer with knee pain

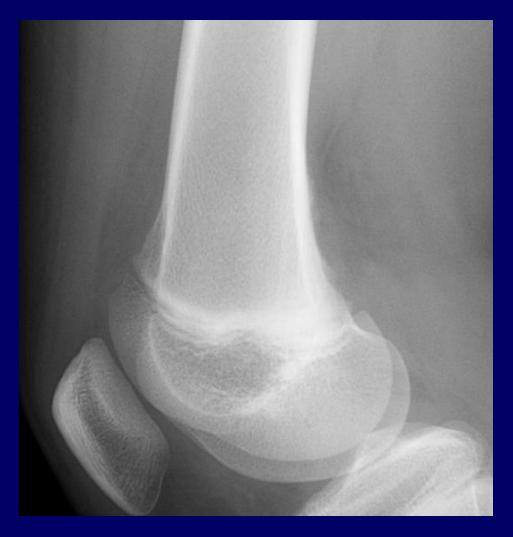

Distal femoral excavation

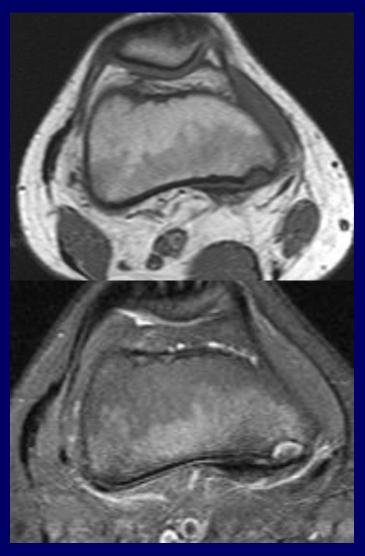

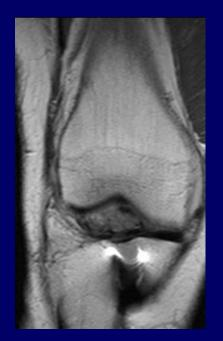

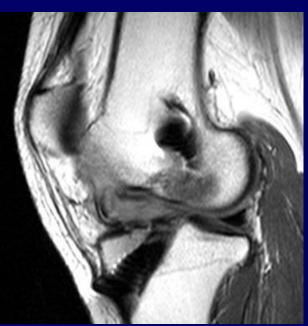

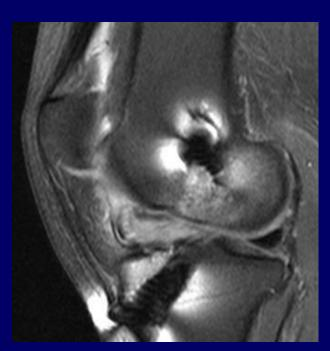

Cyclops Lesion Following ACL Reconstruction

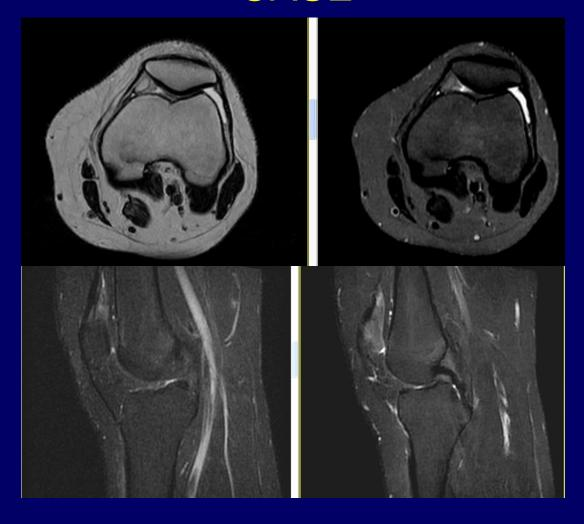

Plica Syndrome

38 year-old who is 7 months pregnant; currently doing martial arts and elliptical to stay in shape;pain right groin for several weeks

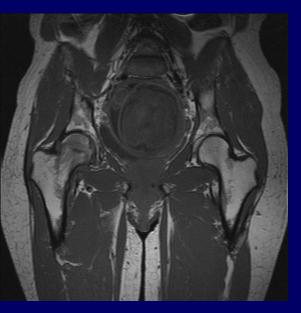

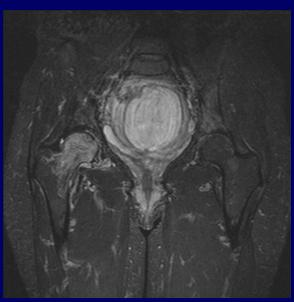

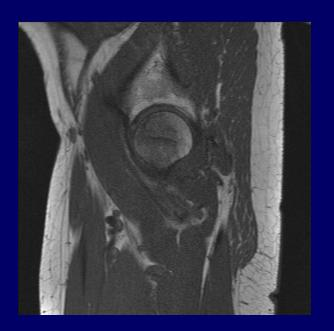

Insufficiency Fracture

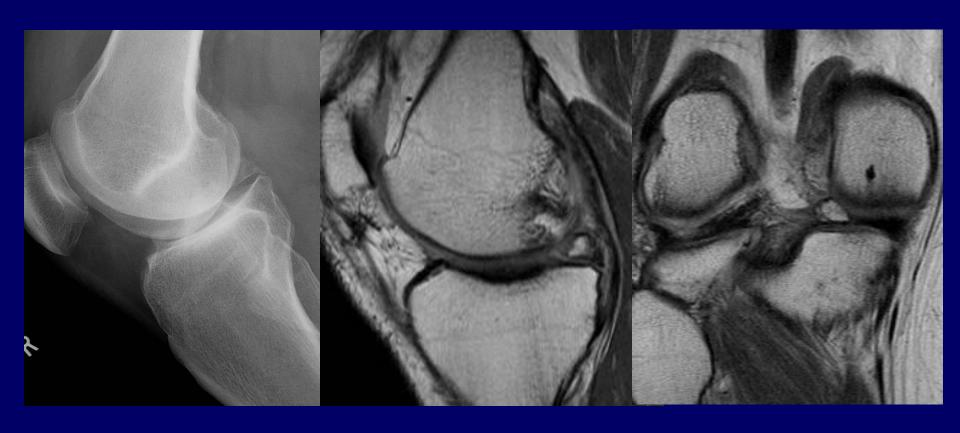

Meniscal ossicle

Plasmacytoma

- Female, 53 YO, without previous history of diseases (breast and thorax are normal)
- Pathologic fracture 1 week ago with local pain.

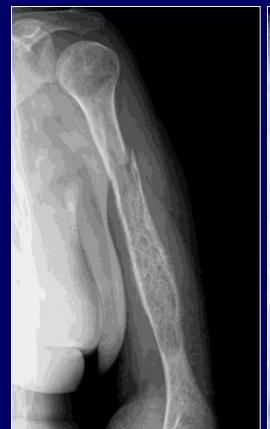

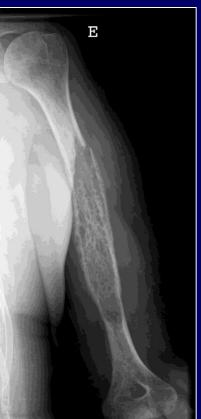

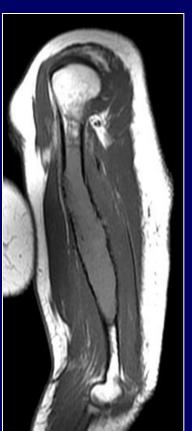

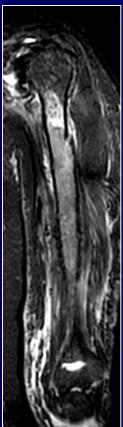

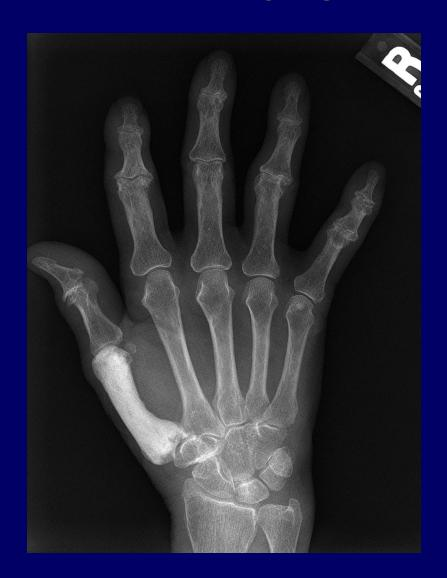

Paget Disease

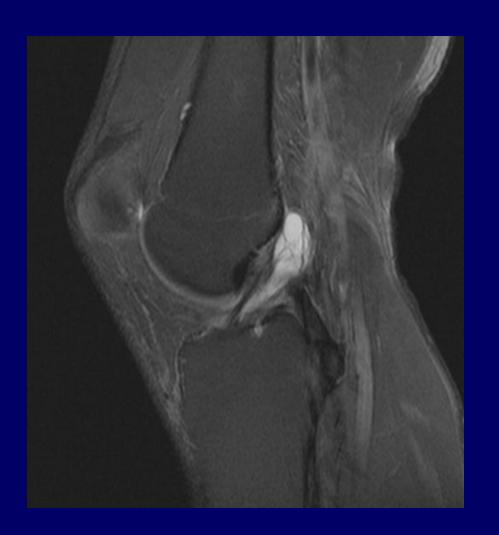

Cystic ACL

CASE 27yo female Osteosarcoma right hip

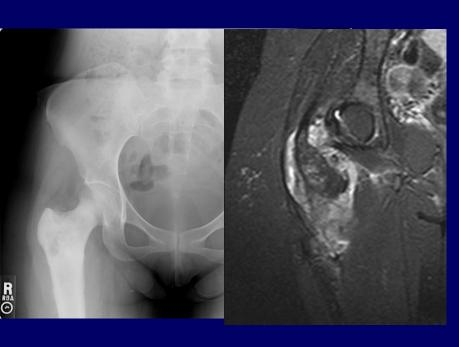

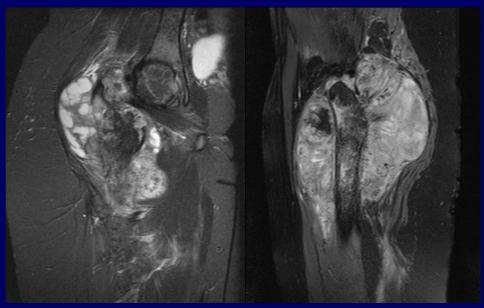

JUNE 2006 AUGUST 2006

52 year old male with hip pain.

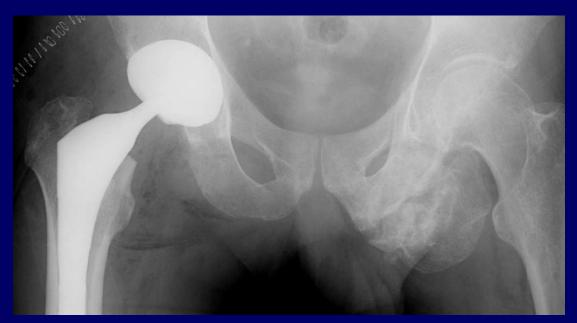

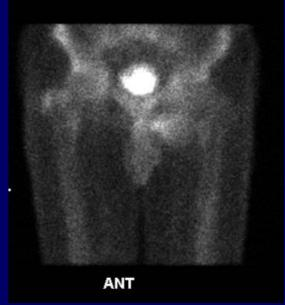

Chronic Avulsive Injury

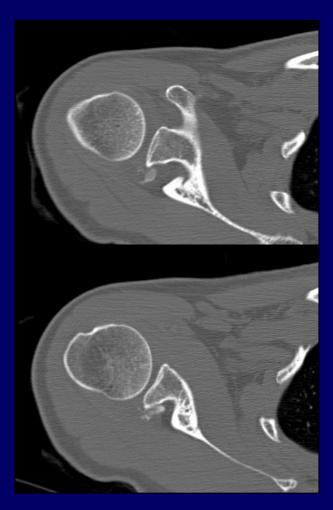

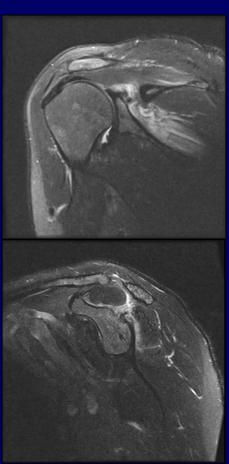

HADD