January 18, 2007

## CASE 40 YEARS OLD PAIN IN HAND

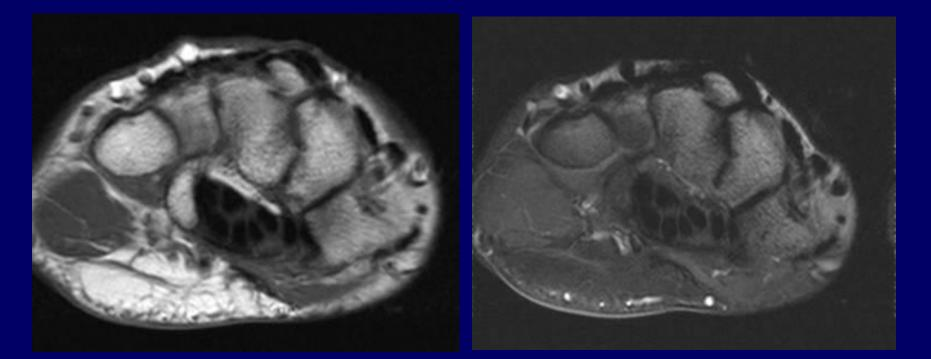

Carpal boss



#### 91 YEARS OLD PAIN ON THE DORSAL ASPECT OF FOOT

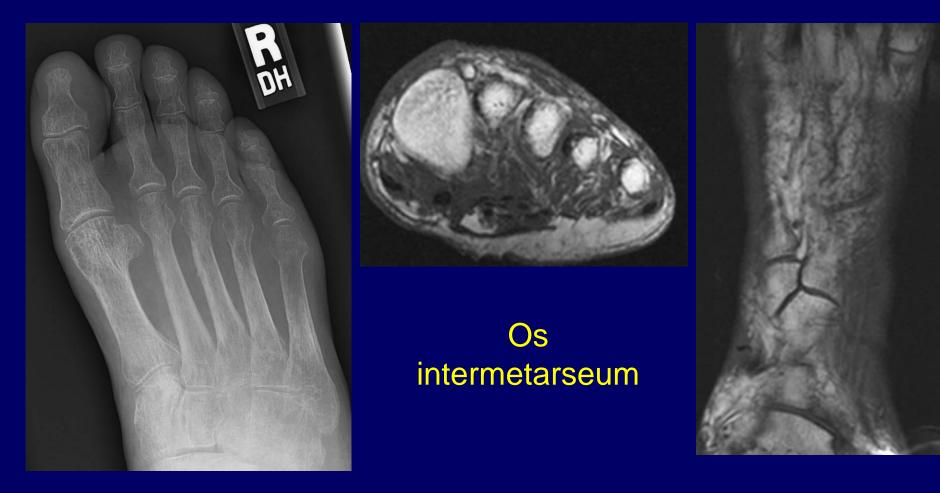



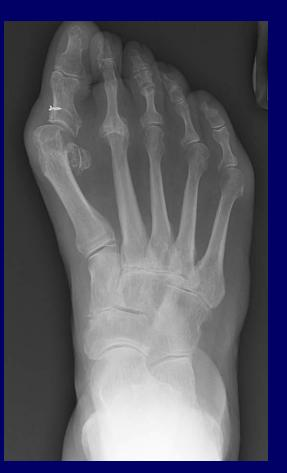

Navicular-cuneiform coalition



#### 73 year old woman with knee pain

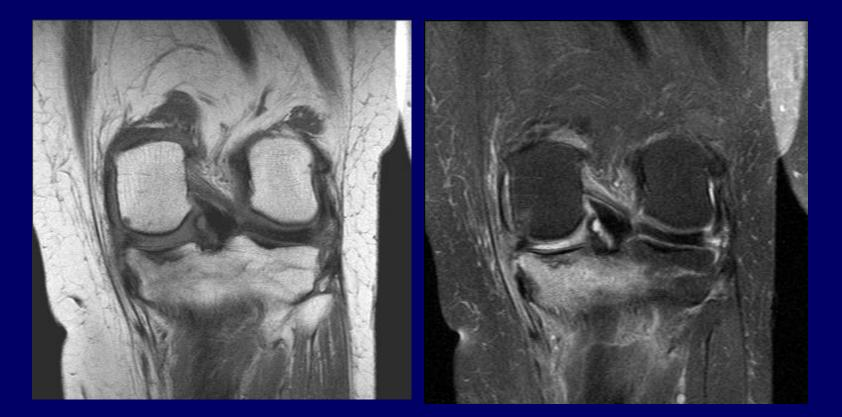

**Insufficiency Fracture (SONC)** 

#### Case

 29 yo female with h/o chronic lower back pain, r/o ankylosing spondylitis

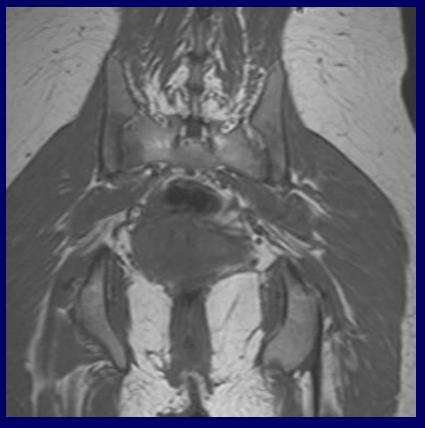

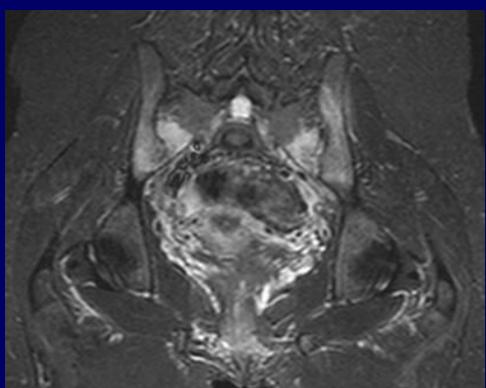

#### Case

#### 17 year old tennis player with medial elbow pain. Subjective sensation of locking.

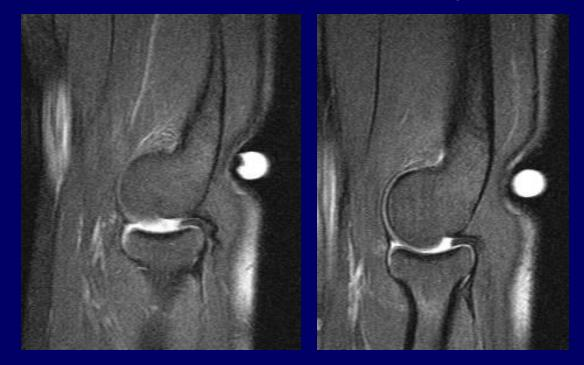

#### Prominent posterior synovial fringe.



# Weightbearing foot radiographs in a patient with foot alignment abnormalities.





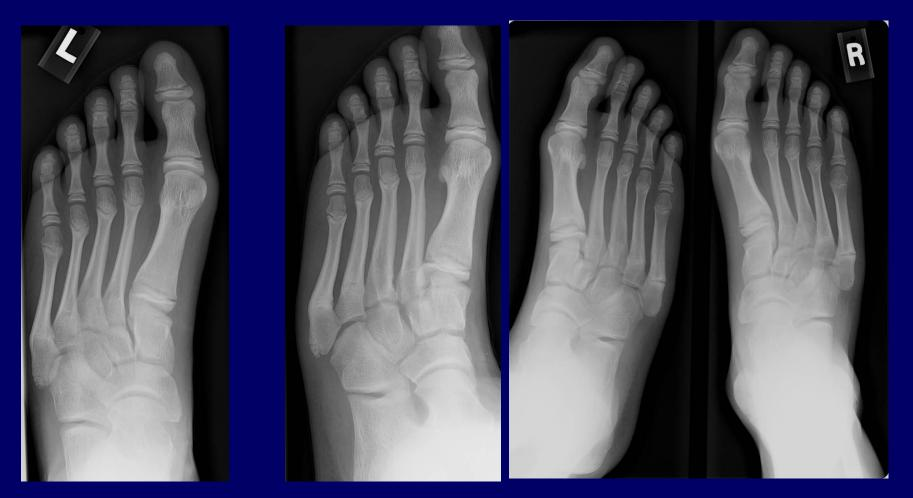

#### Metatarsus adductus with stress fractures



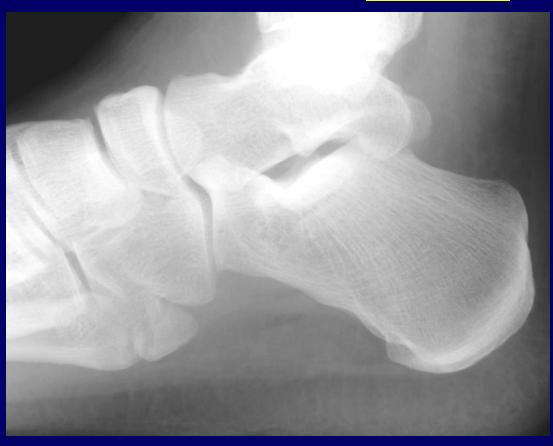

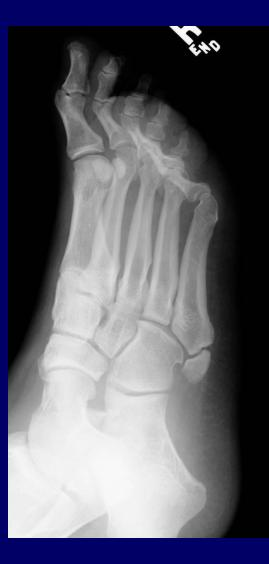



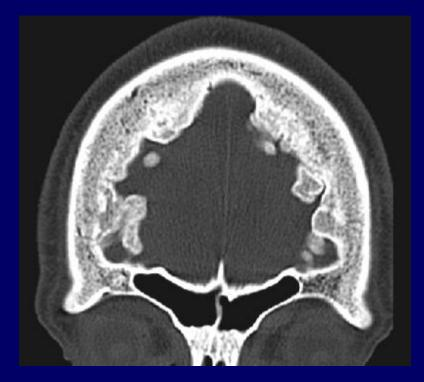

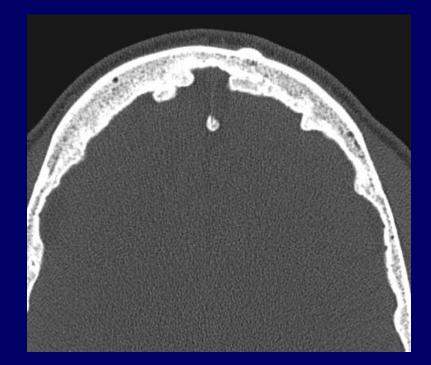



### 20 yr old ATV accident, medial knee pain

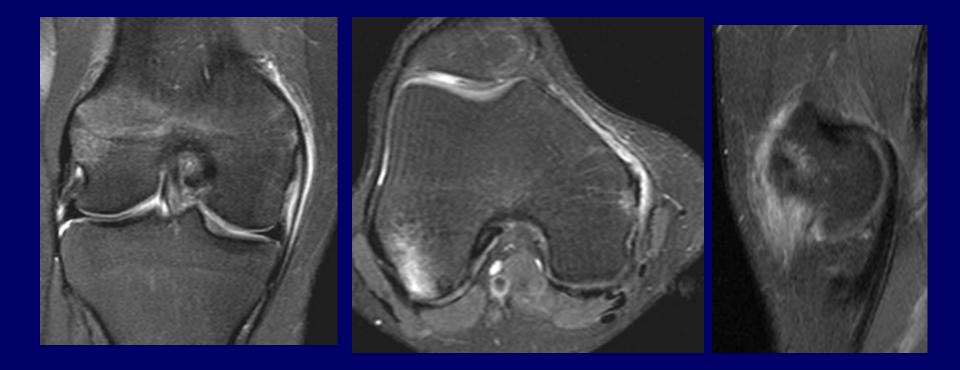

## Pure valgus stress related to external blow to lateral aspect of the knee



## 75 year old female with right shoulder pain

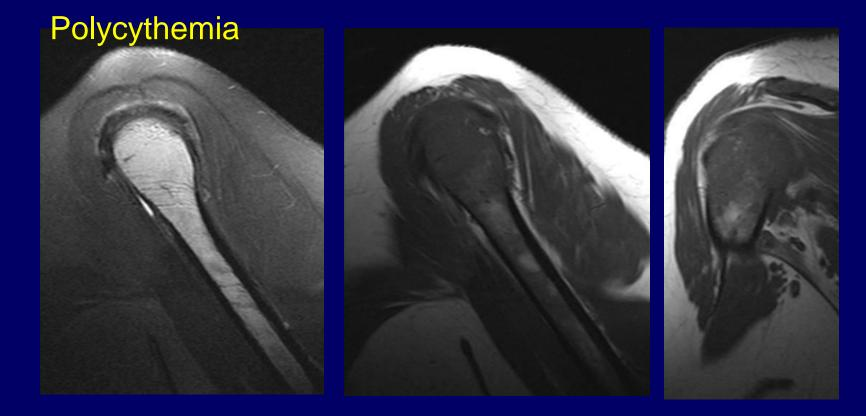



## 79 yo male with shoulder pain

- Large subacromial enthesophyte
- Sarotuberous and iliolumbar ligament calcification
- May represent DISH

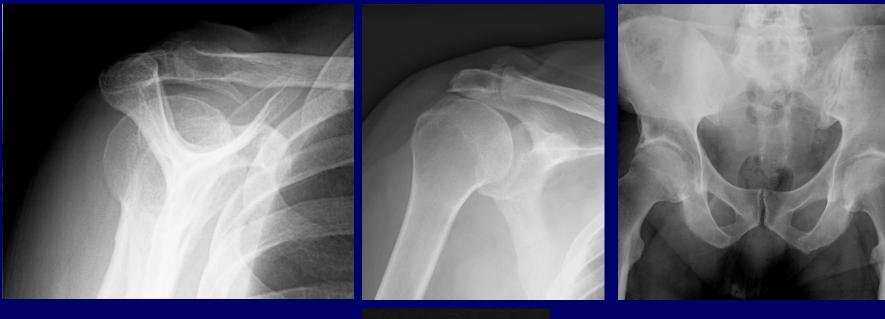

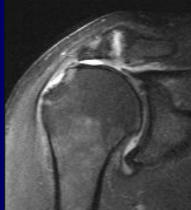



## 16 YO WITH HX OF INJURY 2 YRS AGO DURING WRESTLING WITH CONTINUED PAIN

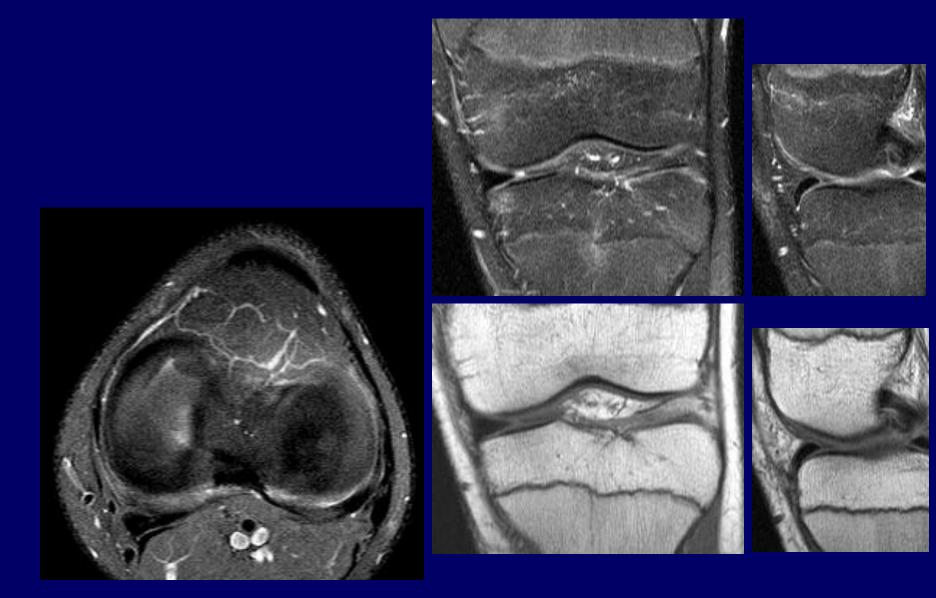

#### **Small Radial Tear**