March 2, 2006

## 34 yo M pitcher w/ pain and "pop" after throwing hard

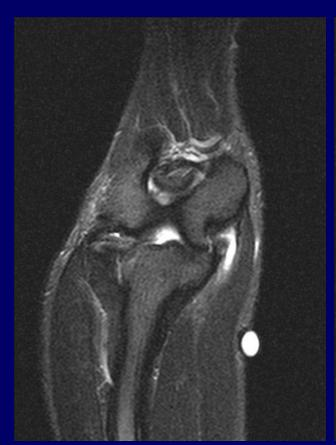

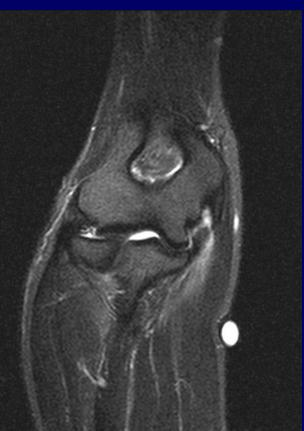

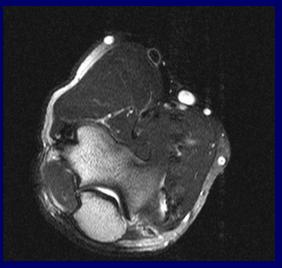

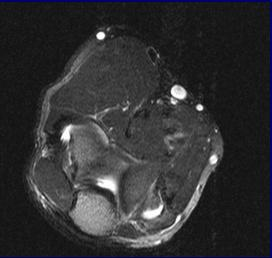

 Acute rupture of anterior band of UCL in background of chronically thickened UCL

## 19 yo M w/ "popping" in shoulder after MVA and airbag deployment 4 months ago

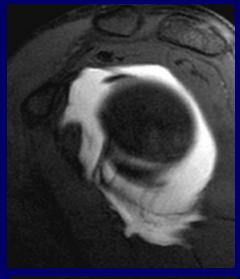

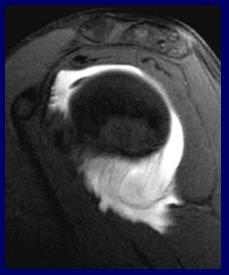

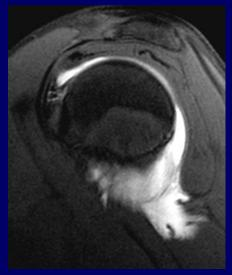

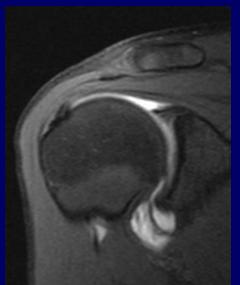

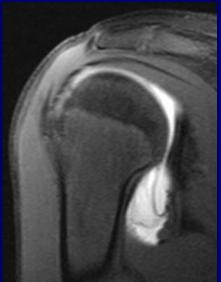

Axillary Pouch, PIGHL Injury

### Suspected PHAGL in a patient with posterior instability and hx of possible remote post. Disloc.

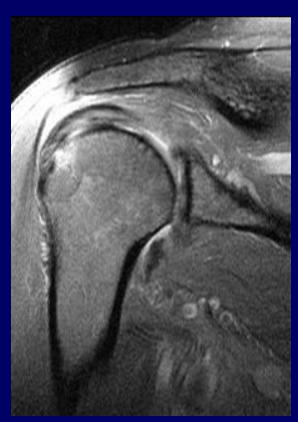

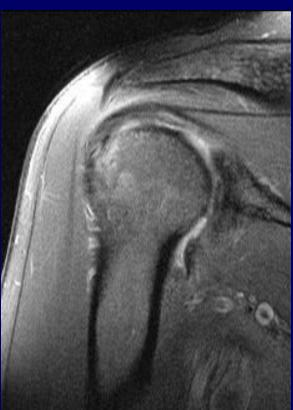

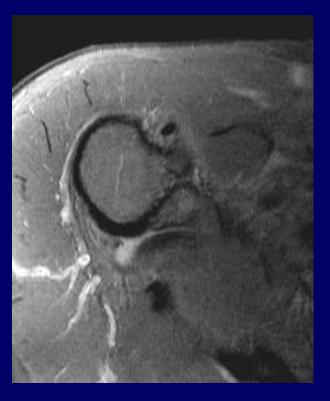

Hx mult prior disloc. With bony bankhart and hill sachs.

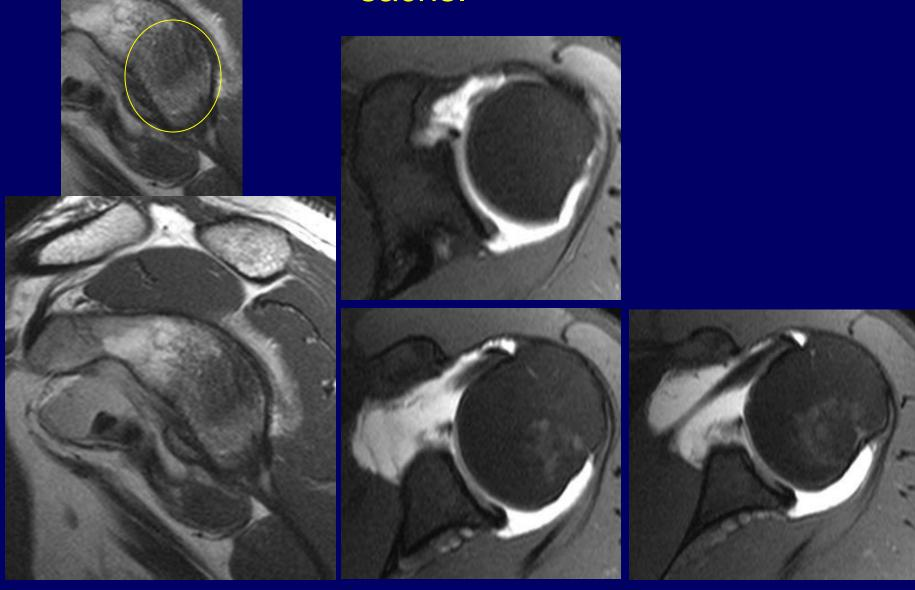

# 64 yo F h/o multifocal degenerative OA, w/ chronic feet pain

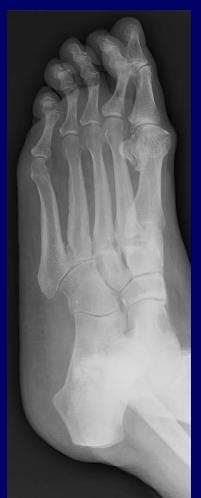

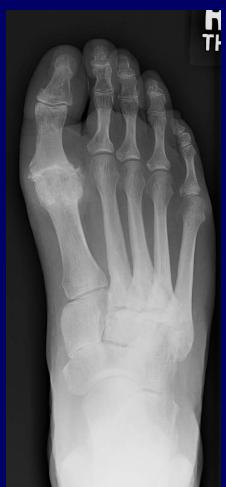

### OA VERSUS GOUT

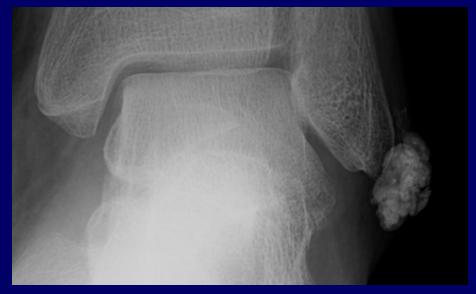

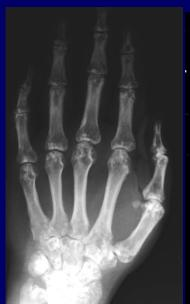

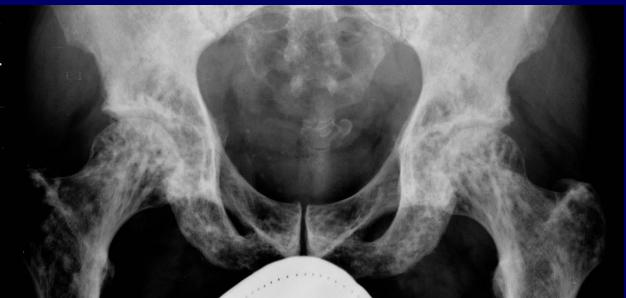

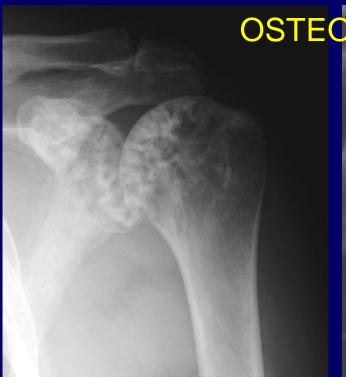

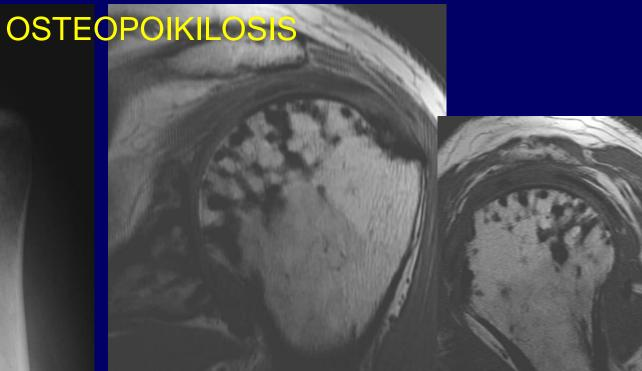

### 48 year old female with dorsolateral foot pain for 2 years. No trauma

Peroneal tubercle hypertrophy and severe peroneus longus tendinosis

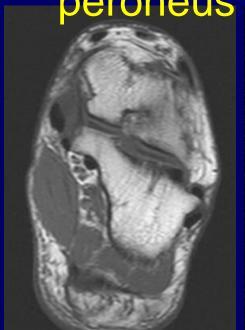

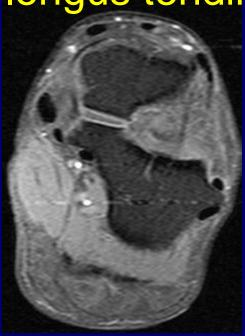

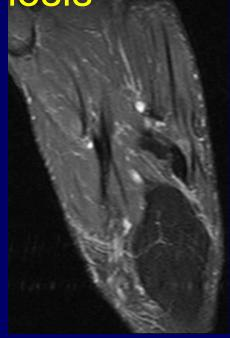

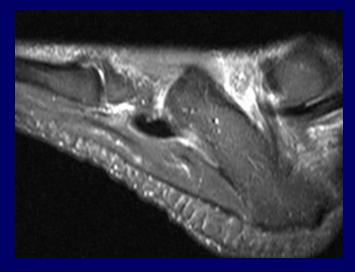

 49 year old woman with hand pain. No history in clinical chart

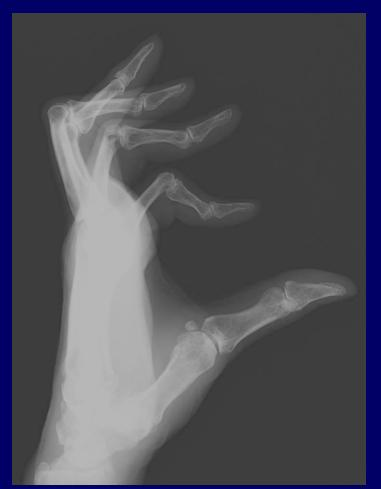

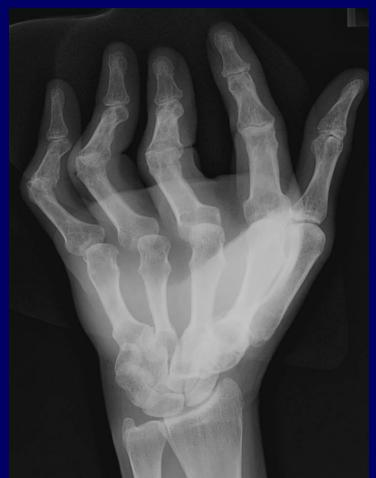

 DDX- Nonerosive arthropathy- SLE, Jacouds arthropathy, less likely sclerodema

## 71 with knee pain over 2 years now with recent worsening over last 6 weeks. No trauma.

- Lateral tibial plateau SONC
- Lateral meniscal complex tear and extrusion as well as medial meniscus

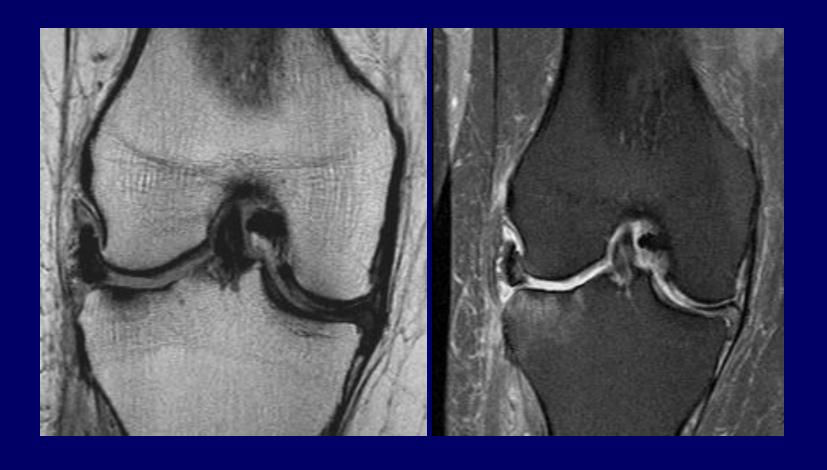

### 36 year old female with knee pain on weightbearing and joint stiffness

Mucinous cystic degeneration of ACL with Intraosseous and paracruciate ganglion cysts at tibial attachment

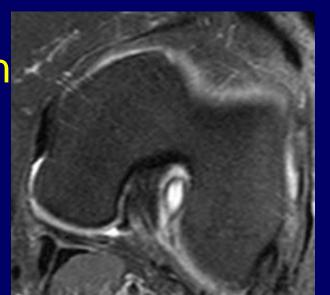

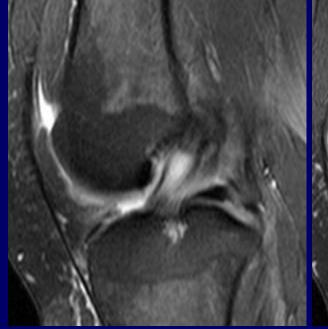

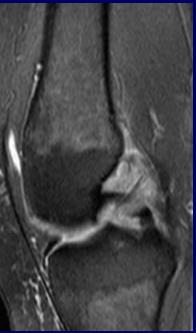

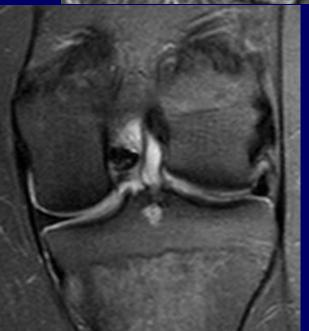

### 38 year old female with left knee injury

# Complete mid substance ACL tear with entrapment of tibial stump which is displaced anterocentrally into intercondylar notch

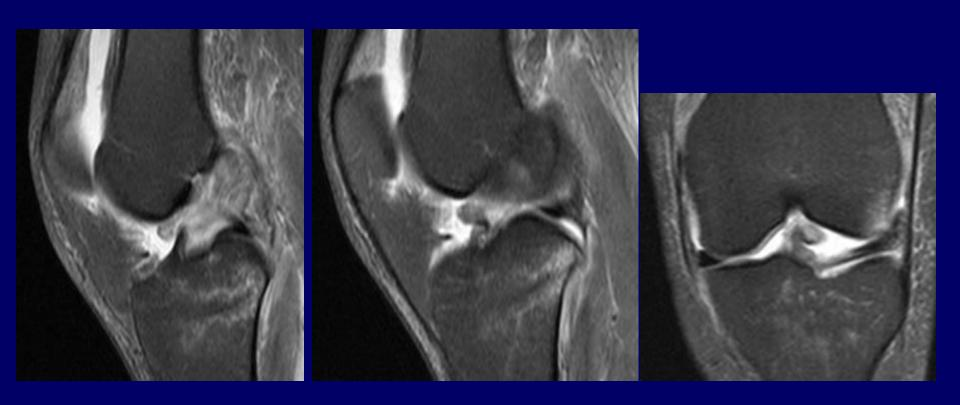

80 year old with knee pain after round of golf. Had bloody joint aspiration but no crystals. Please evaluate for inflammatory process, PVNS, internal derangement.

Findings: suggestive of a suprapatellar syndrome, manifested by thickened synovium and plicae consistent with hemosiderin correlating with bloody aspiration.

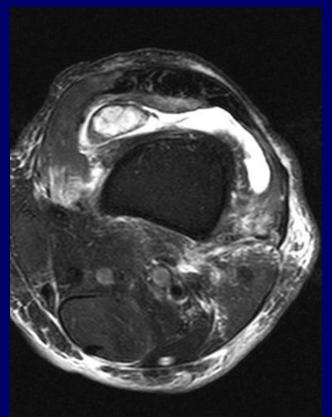

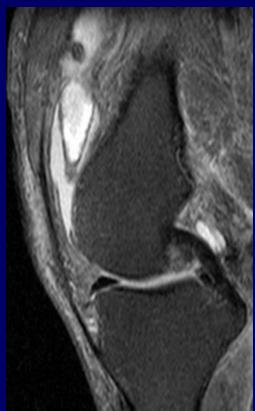

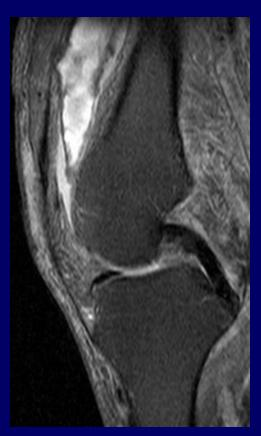

23 YEAR OLD BASEBALL PLAYER FOR THE MARLINS.

IN 2002 HAD A GANGLION CYST ASPIRATED.

PLEASE EVALUATE FOR RECURRENCE OF CYST.

### Recurrent ganglion cyst

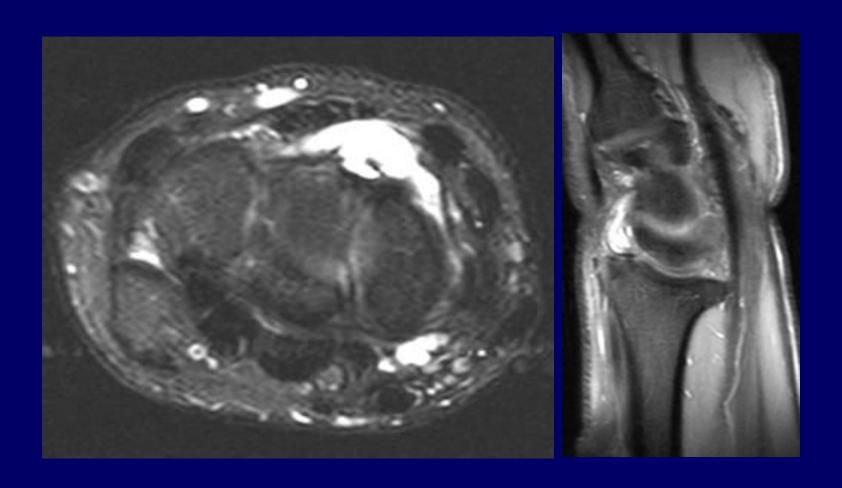

47 YEAR OLD WITH
SESSILE
OSTEOCHONDROMA
OF DISTAL FEMUR

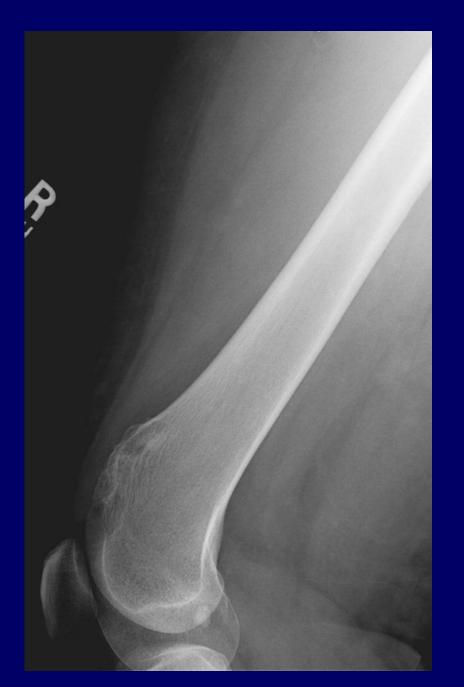

#### **Erosive Osteoarthritis**

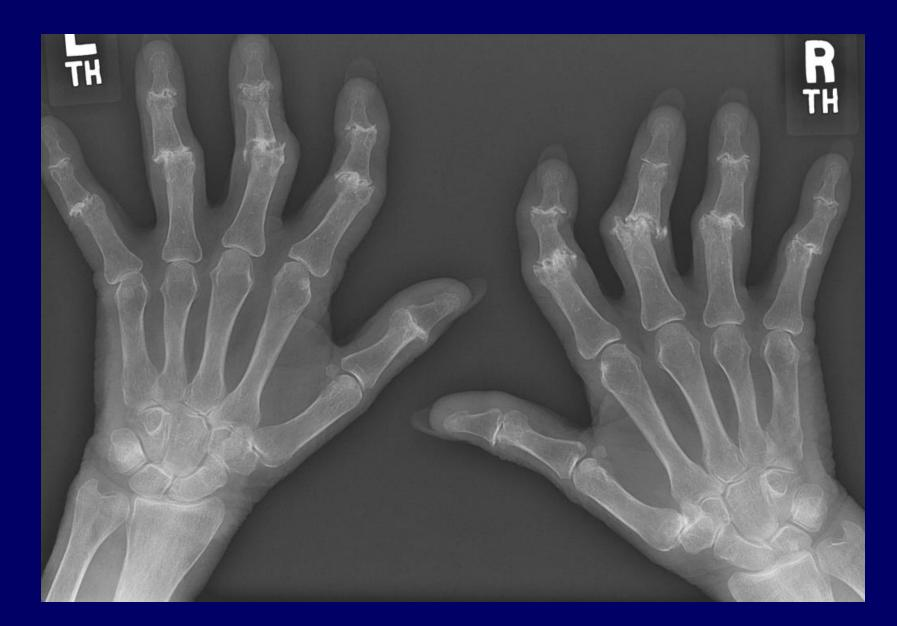

### 80 yo female with hand pain

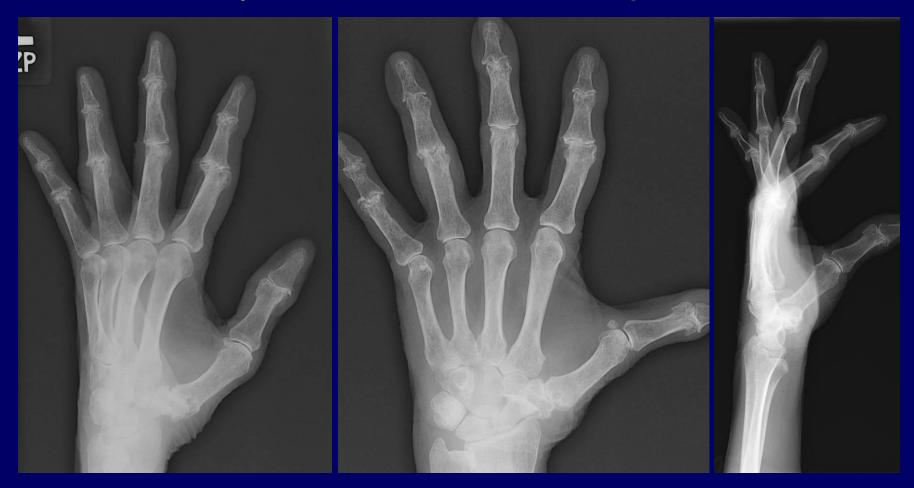

Marked central erosions in PIP and DIP joints with seagull appearance representing erosive OA

### 36 yo M with h/o dislocation

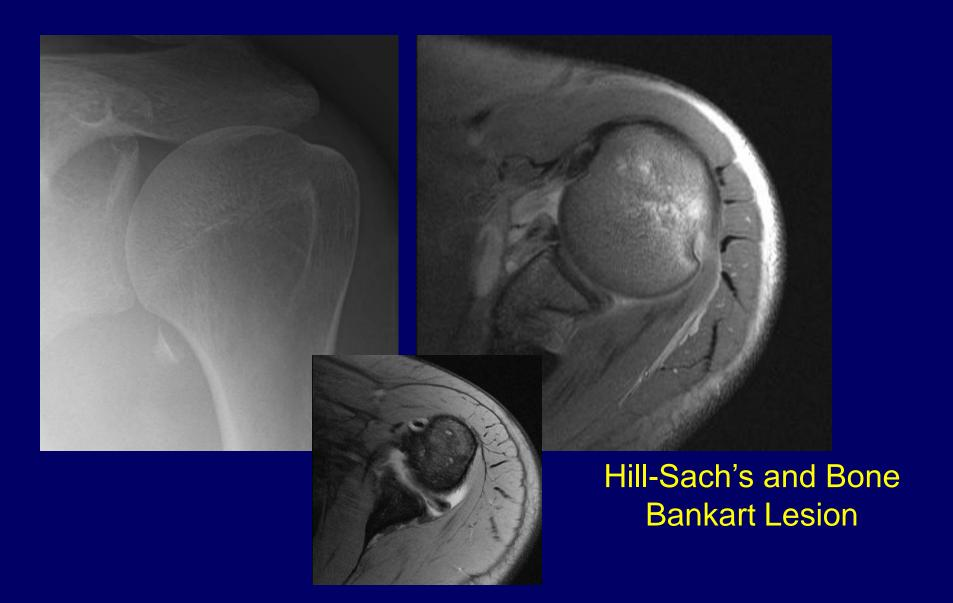

### 65 yo female rule out rotator cuff tear

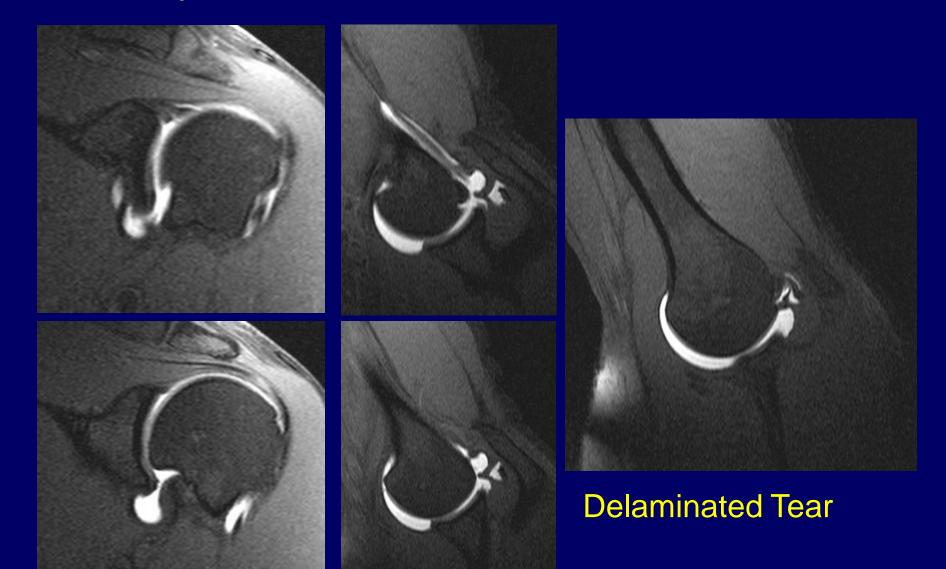

Knee pain.

TC/MP

YE 700280350

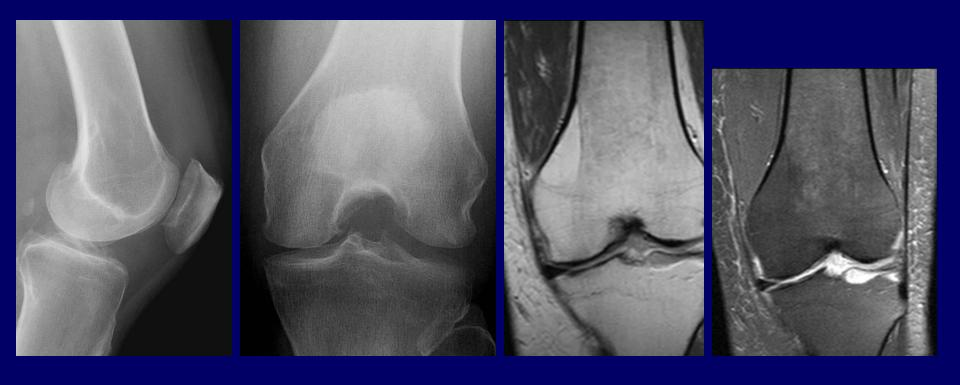

### Intraosseous lipoma

### 55 yo woman with left shoulder pain.

TC/AG

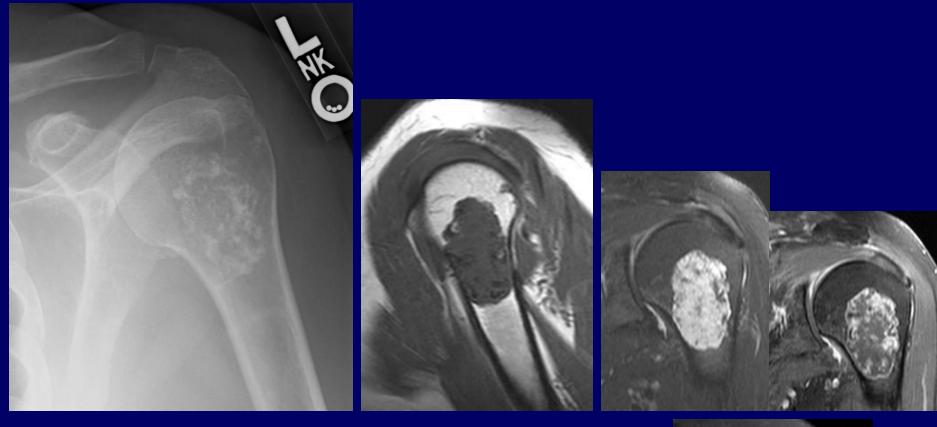

Low grade chondral lesion. Biopsy recommended.

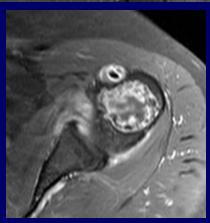

History of osteomyelitis

TC/TH

LM607261926

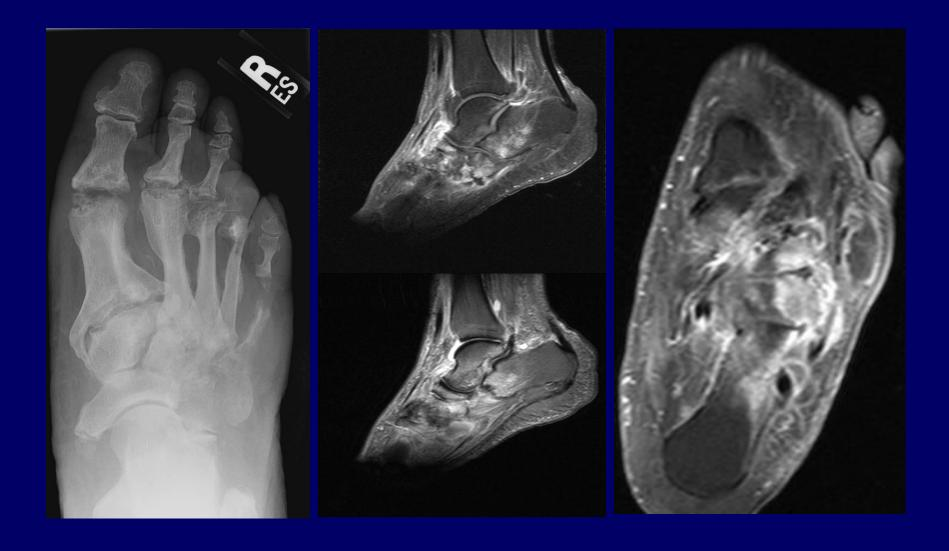

Infected Charcot joint

## 55 year old non diabetic female with ankle injury while walking upstairs 5 days ago

## Partial tear of deep fibers of Achilles tendon with avulsion of calcaneal tuberosity

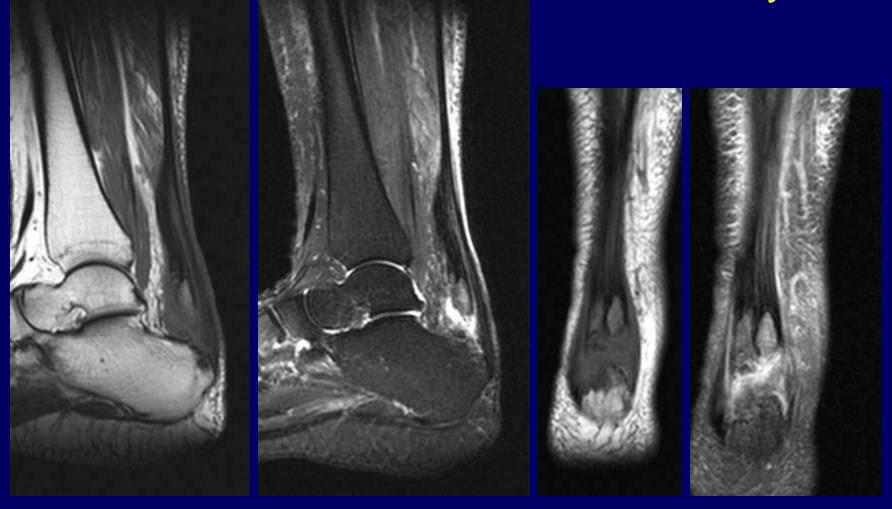

# 56 year old male with right wrist pain. Occupation is construction engineer.

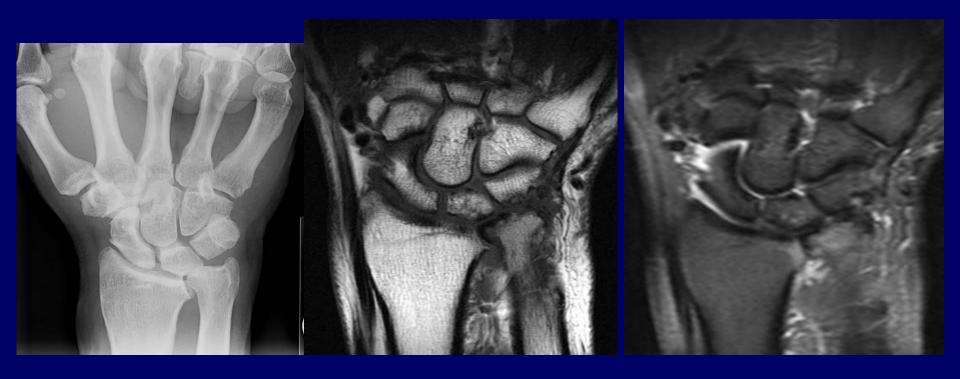

## Ulnocarpal abutment

#### Snuff box tenderness

#### Scaphoid waist fracture non-union with Humpback morphology

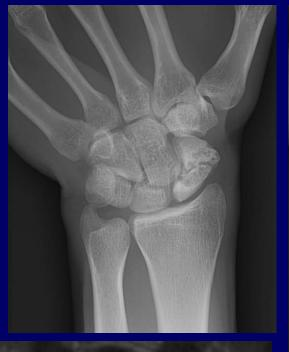

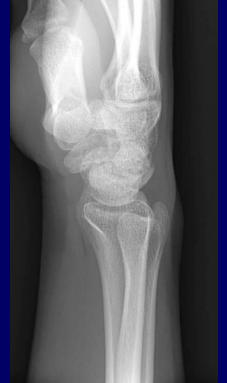

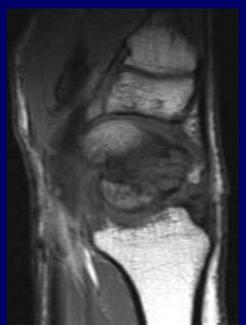

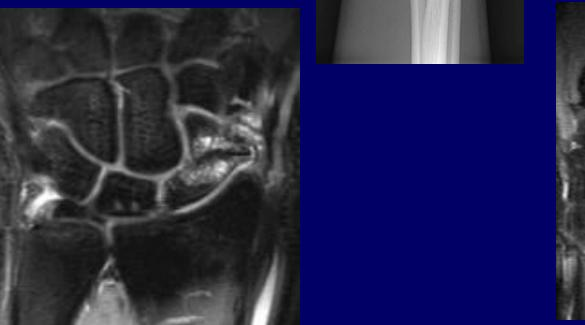

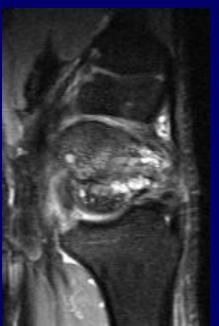

#### **TRAUMA**

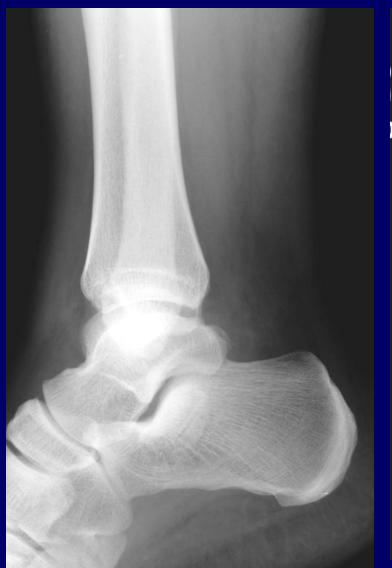

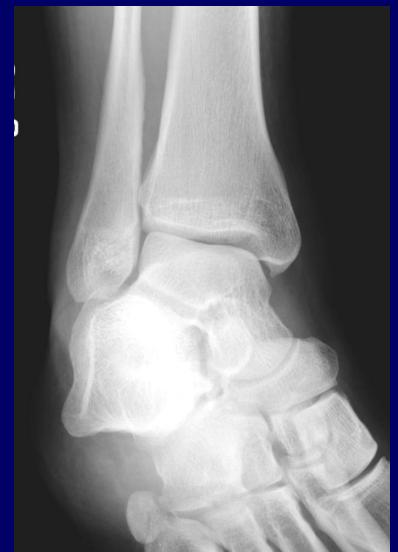

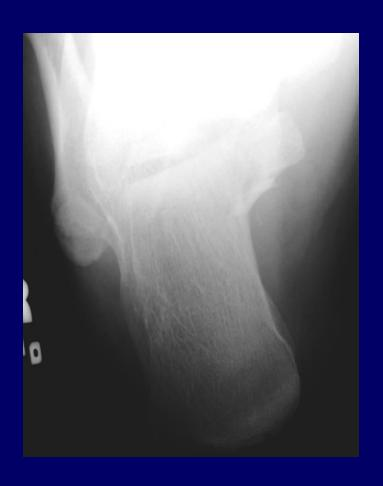

65 y/o with back pain. No plain films unfortunately.

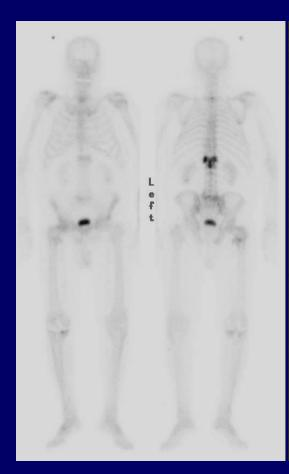

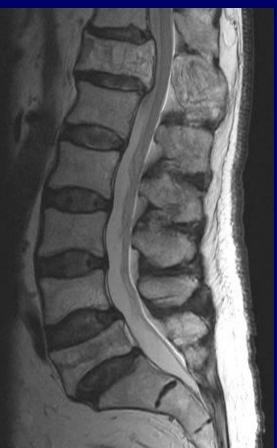

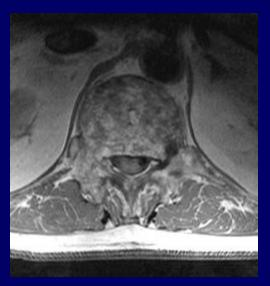

Paget's disease

Weightbearing foot radiographs in a patient with foot alignment abnormalities.

LEFT RIGHT

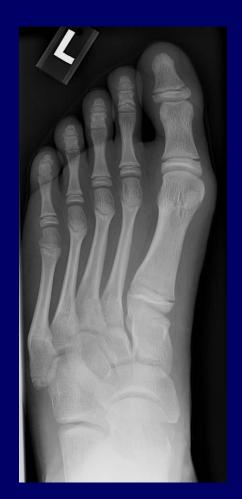

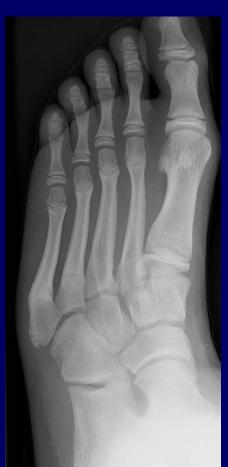

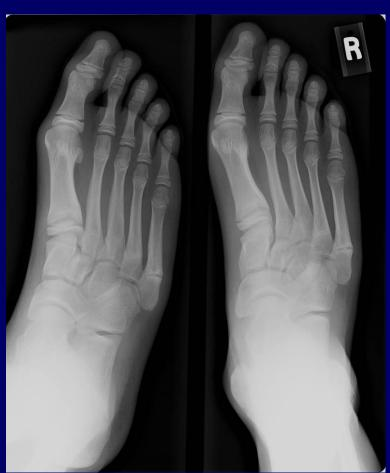

Metatarsus adductus with stress fractures

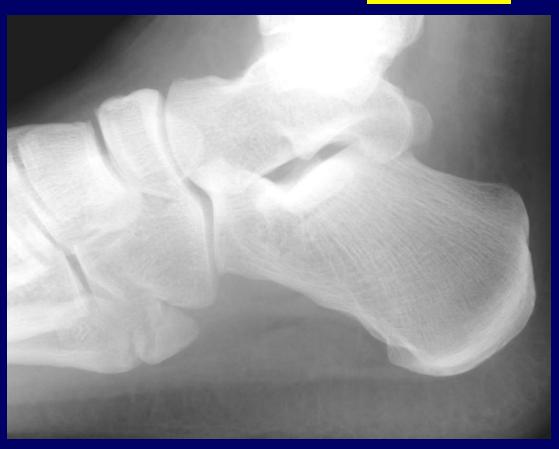

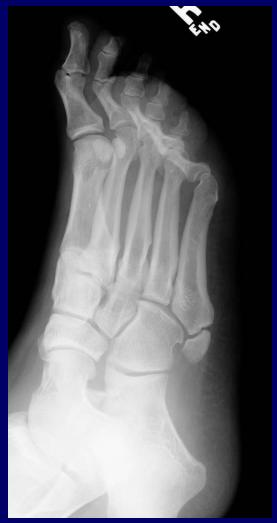

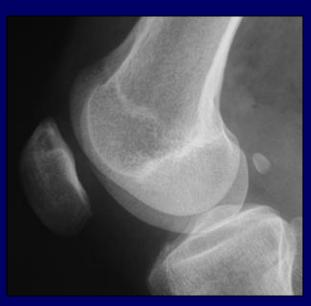

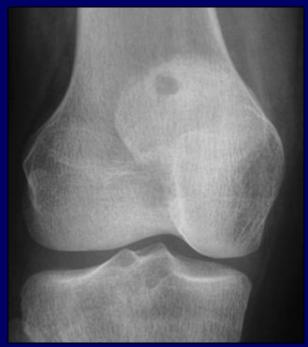

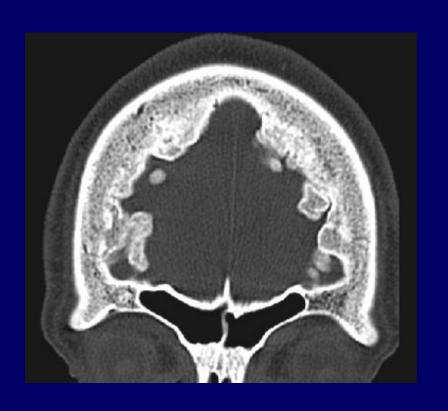

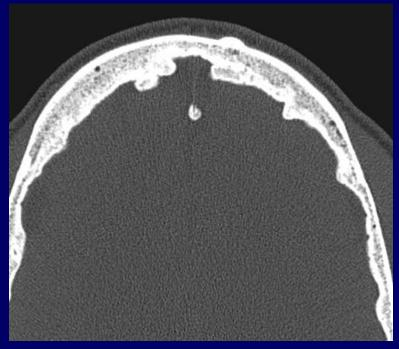

## 81 y/o female with chronic THA staph infection on suppressive ABX

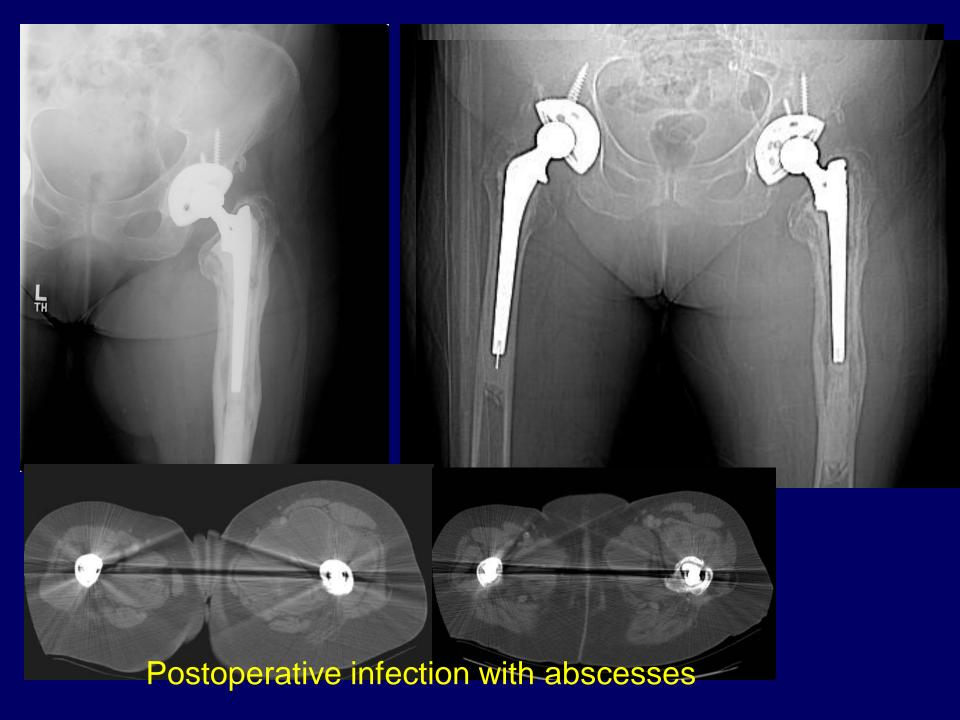

20 yr old ATV accident, medial knee pain

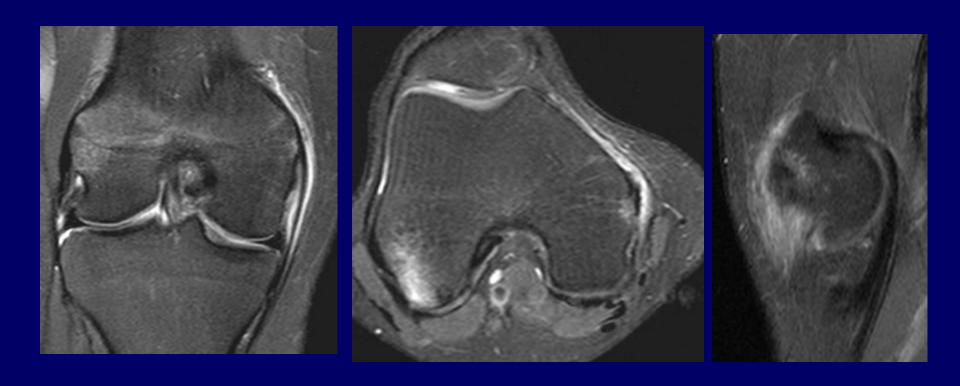

Pure valgus stress related to external blow to lateral aspect of the knee