January 19, 2006

RHEUMATOID ARTHRITIS

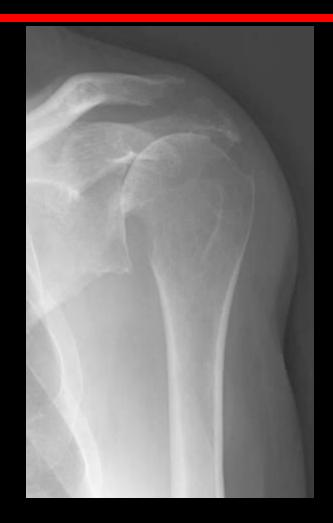

HEMOCHROMATOSIS

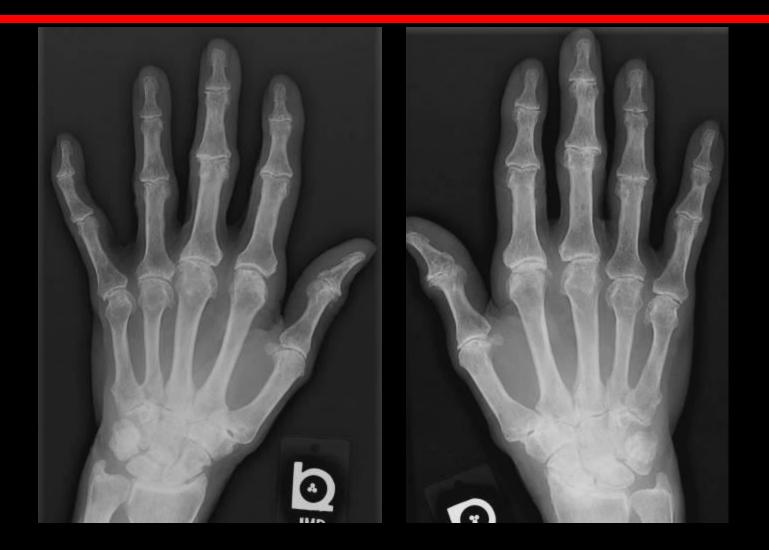



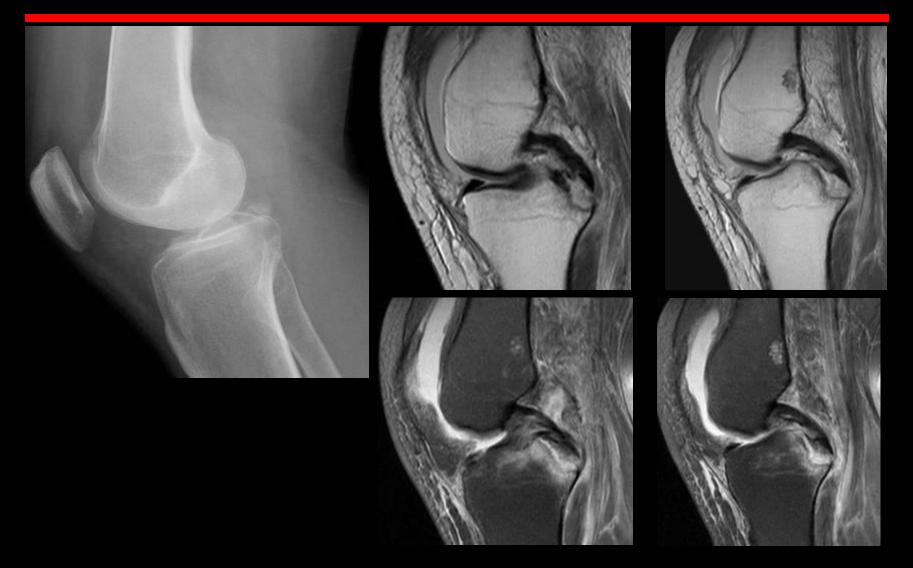

GREATER TUBEROSITY FX

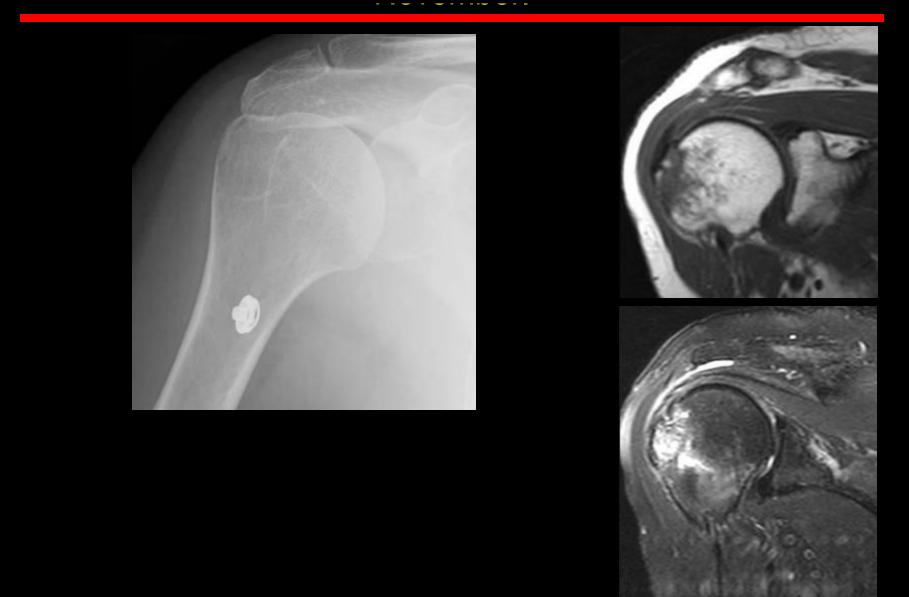

TRANSIENT MARROW EDEMA, SONK, INSFY FX, AVN ?

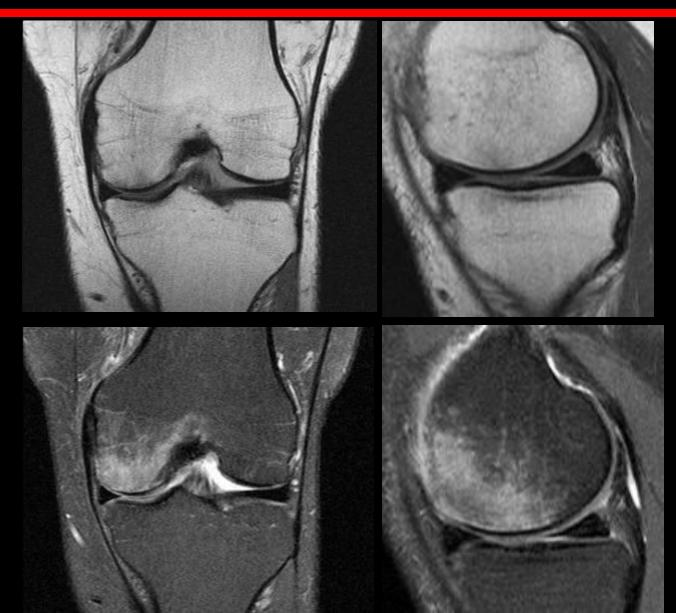

PREFEMORAL FAT INFLAMMATION

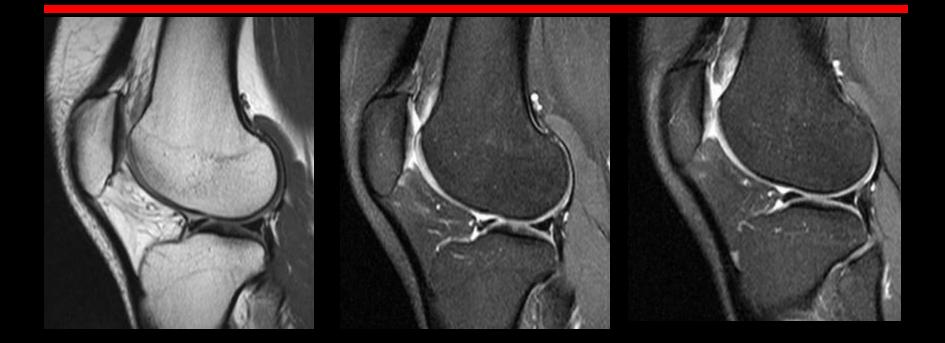

Osgood-Schlatter?

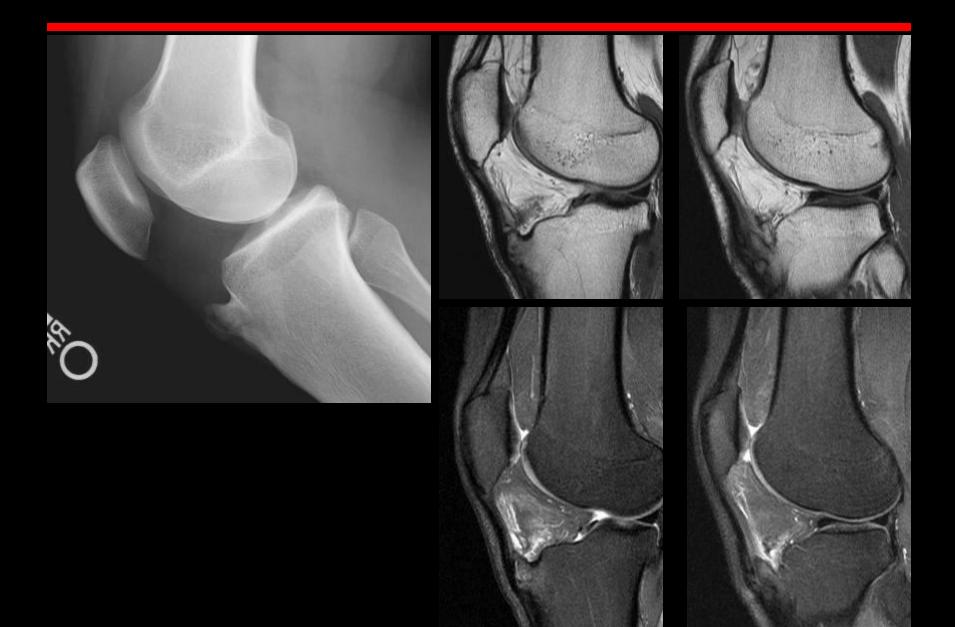

SLAC VS PYRO-PHOSPHATE ARTHROPATHY

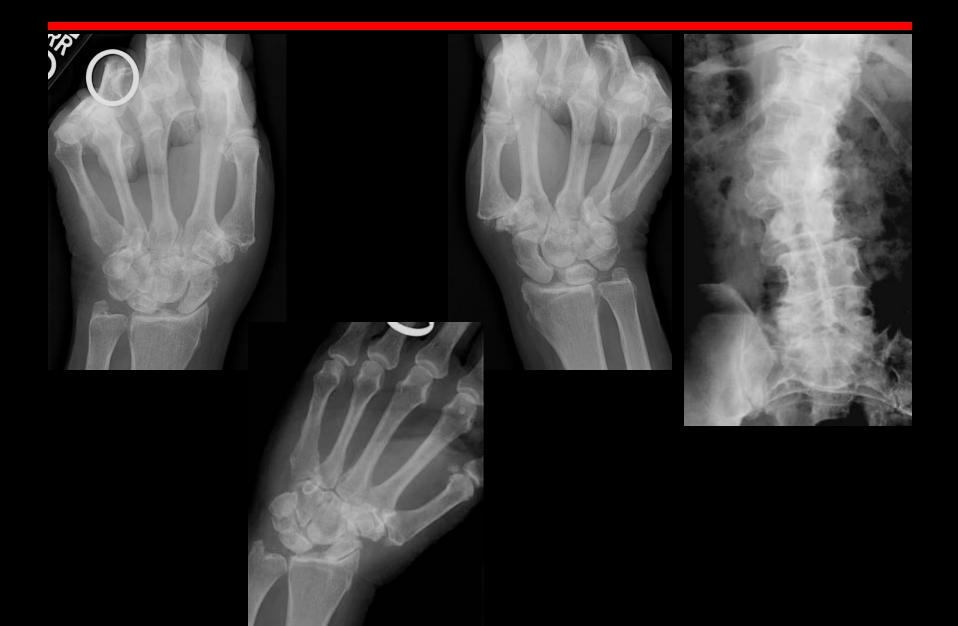

79 y/o female with "erosive osteoarthritis" by IDXRAD report. Suspected rheumatoid arthritis by rheumatology consult. Patient also has history of osteomyelitis of distal finger ?5th. Reports also suggest CPPD arthropathy.

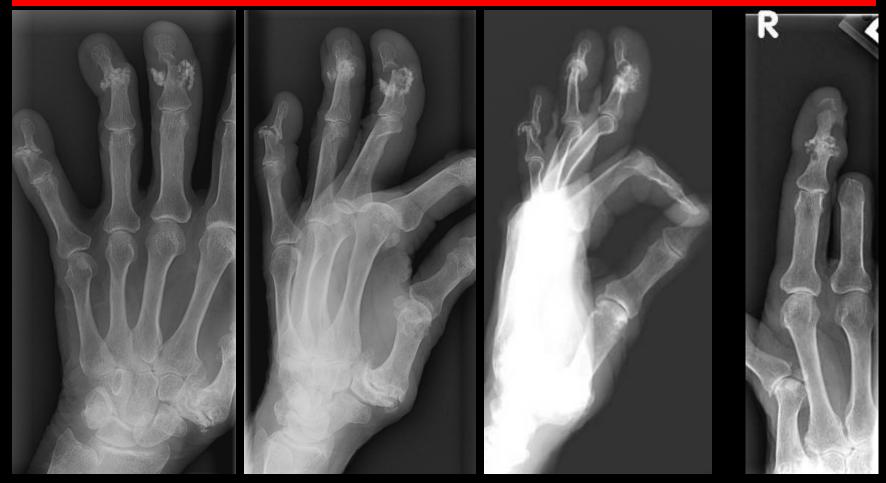





Schwannoma with fluid level

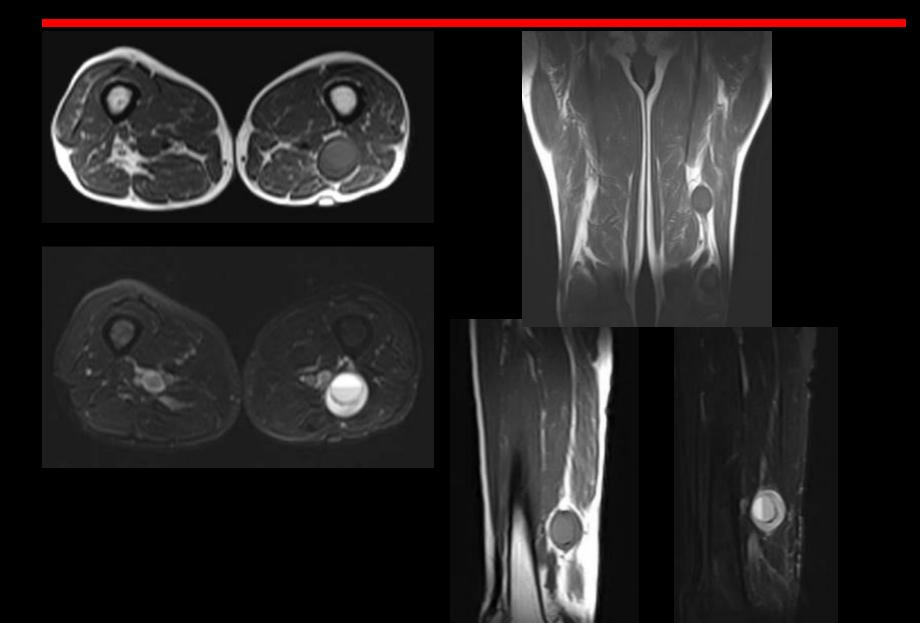

Plica and synovitis

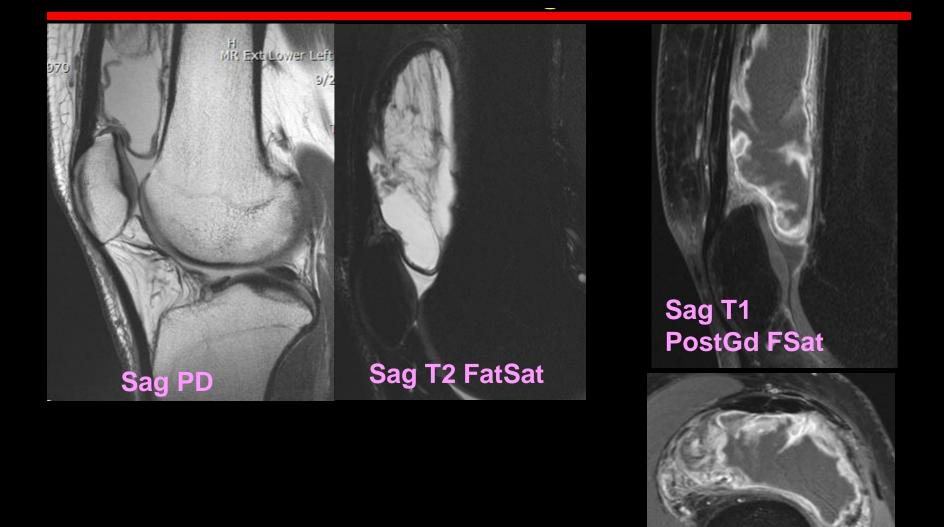

Axial T1 PostGd FSat

Post labral tear and ganglion cysts

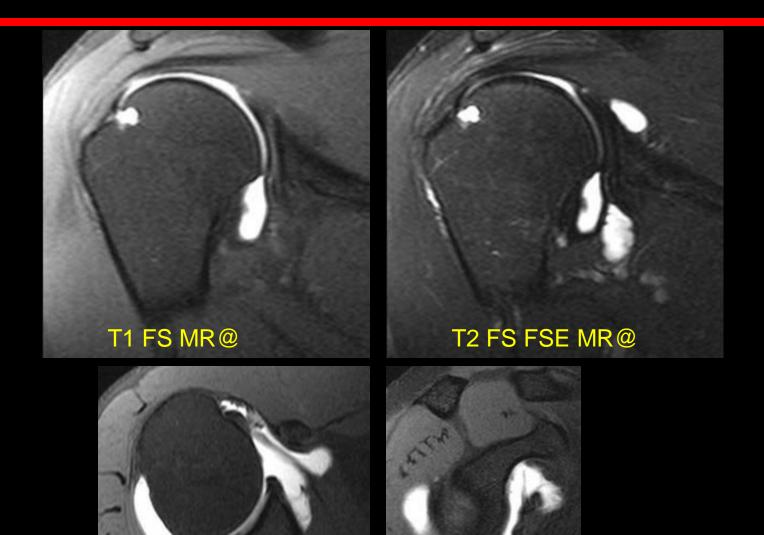

Freiberg's infraction

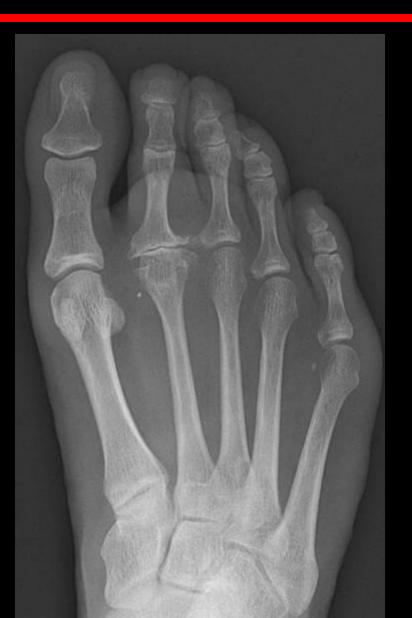

Condensing osteitis

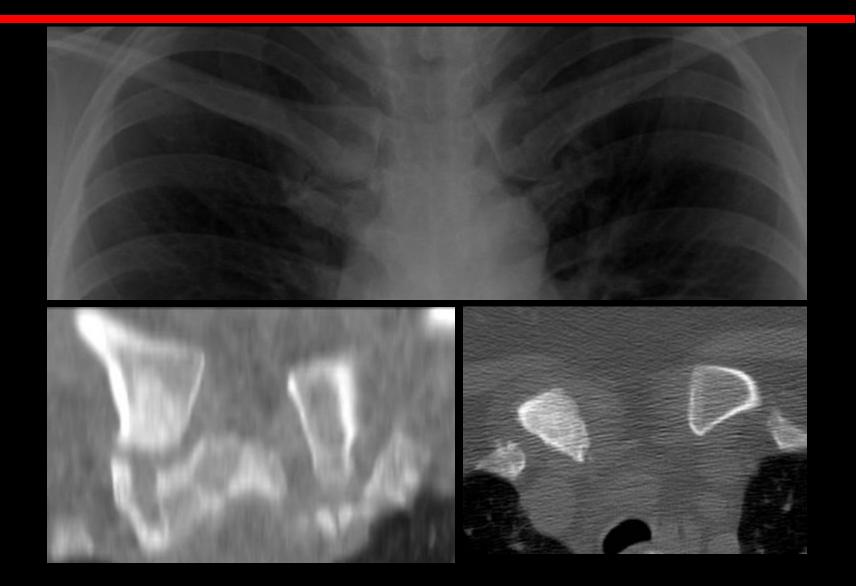

Sublabral recess/hole vs. SLAP

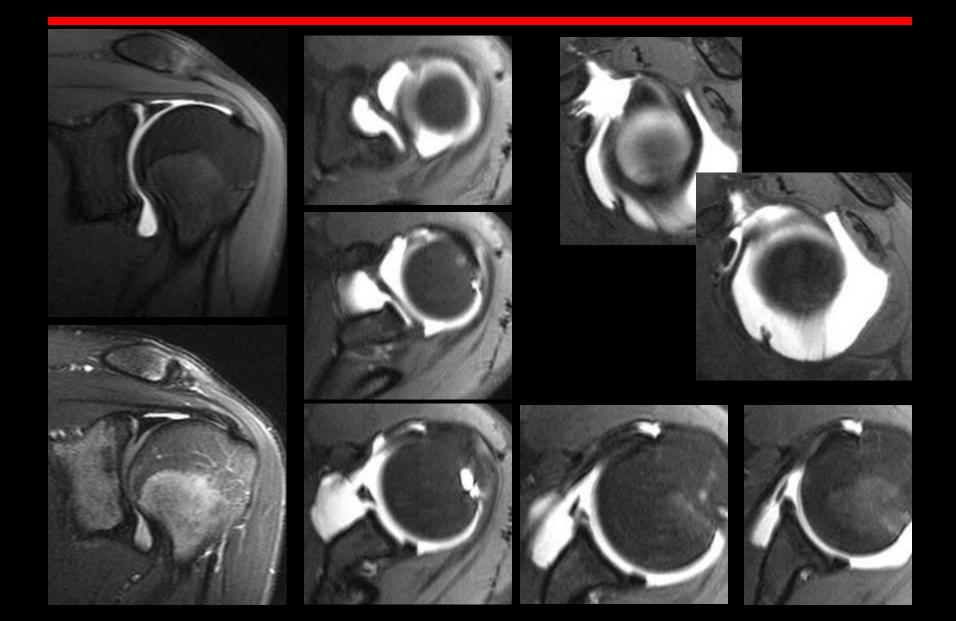

EPIPHYSEAL LESION DISTAL FEMUR

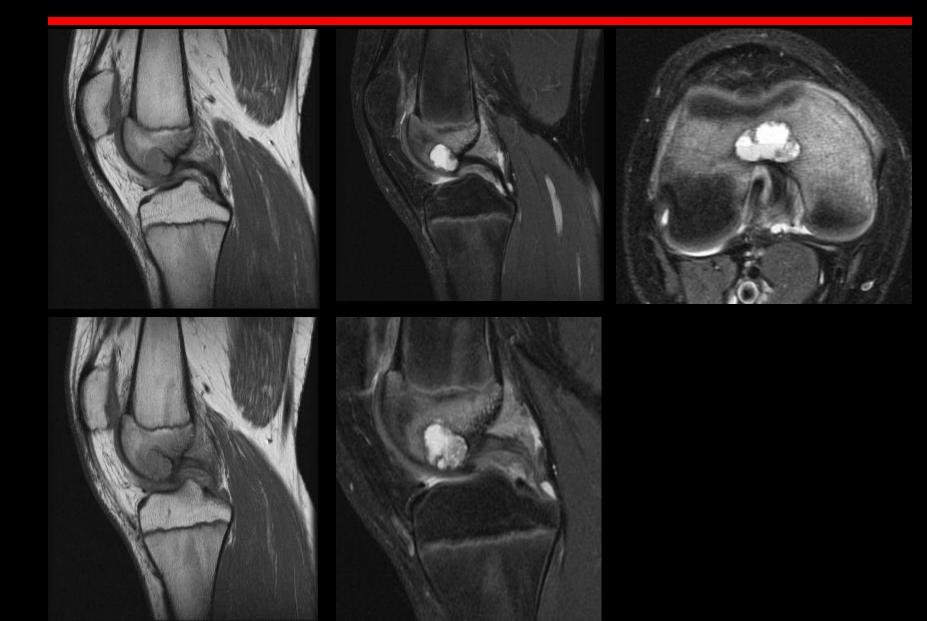

Shoulder pain

