OCTOBER 6, 2005

Direct injury bone bruise

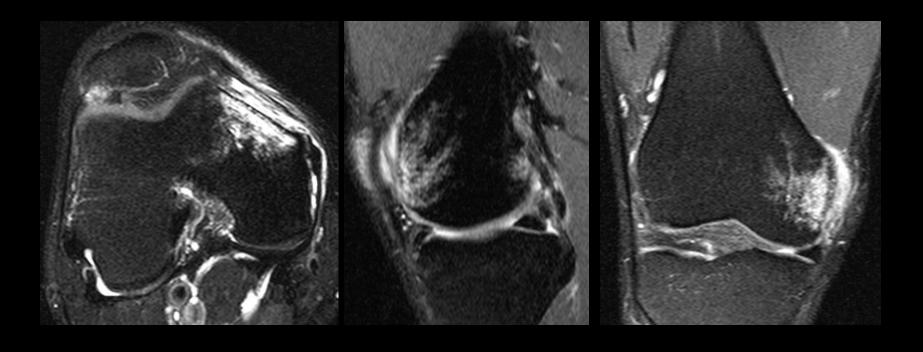

Cyclops Lesion

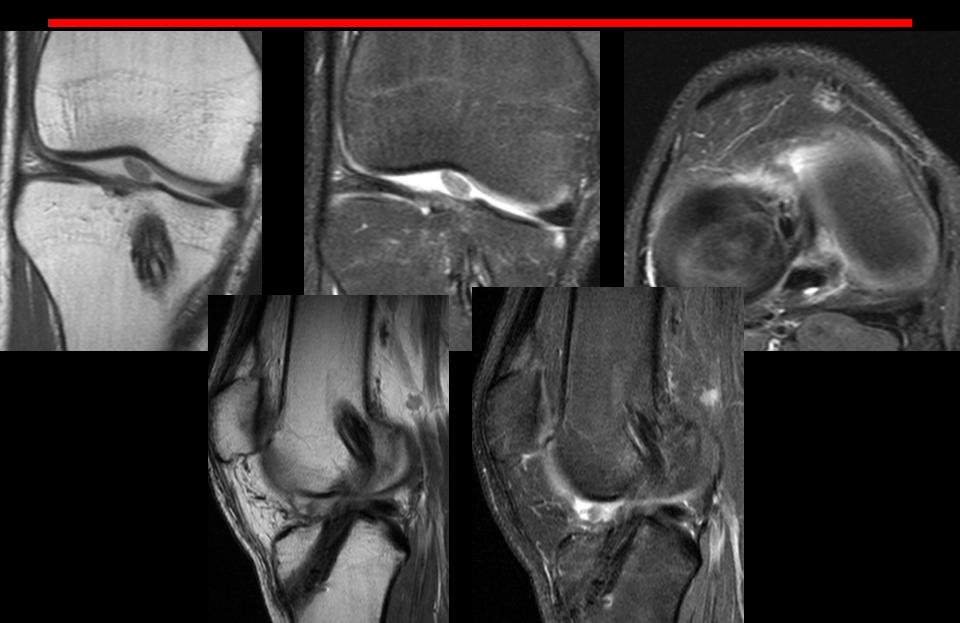

Knee dislocation

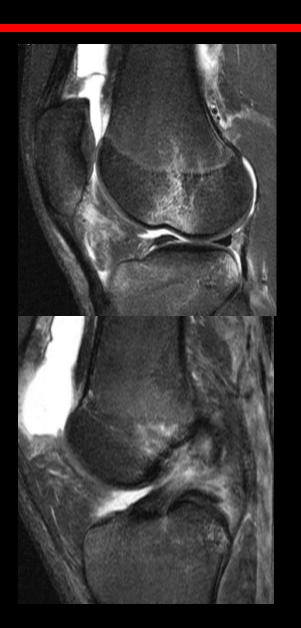

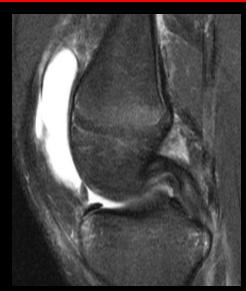

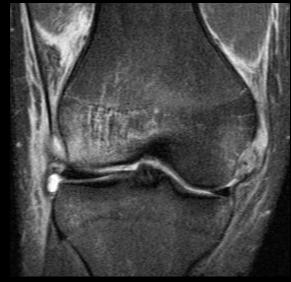

Hip dysplasia with stress fracture

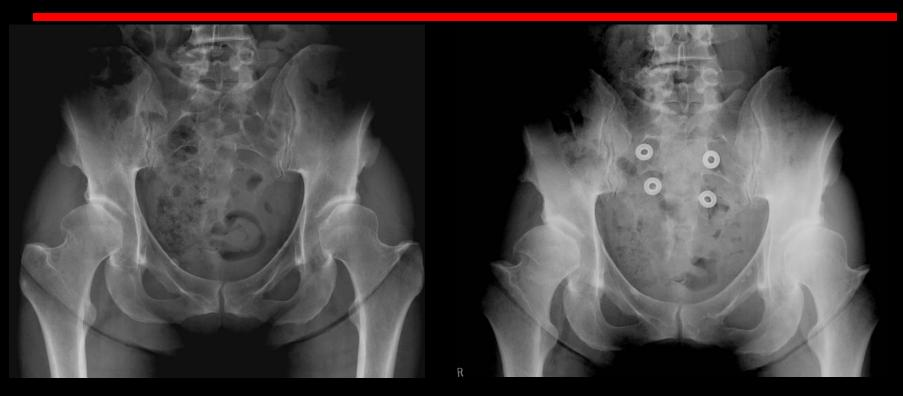

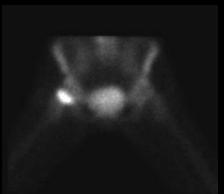

Ankle fracture with blister

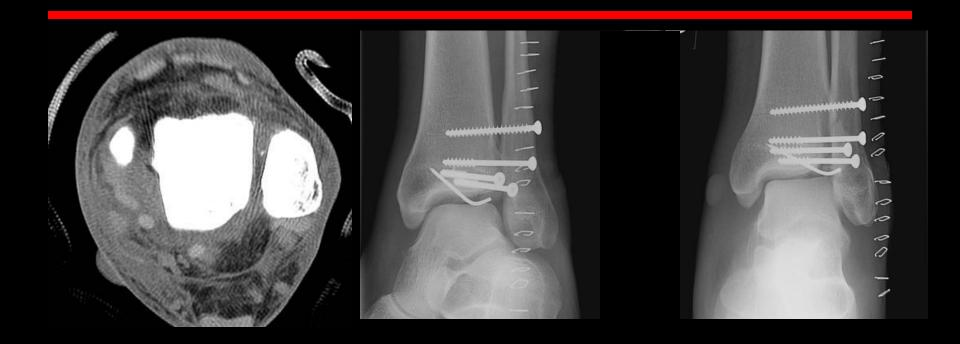

DISH

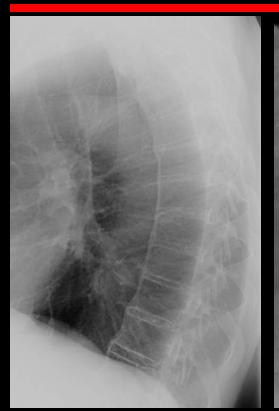

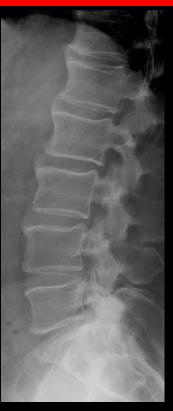

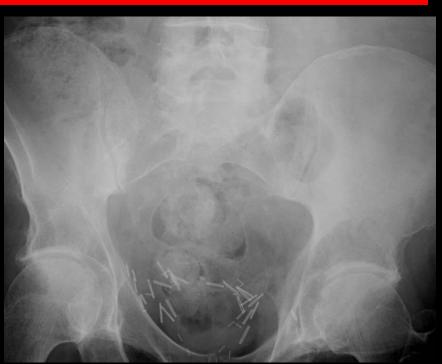

Meniscal cyst without tear

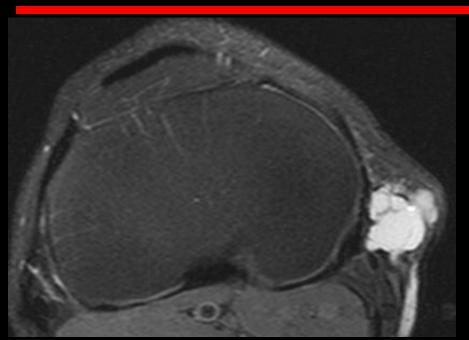

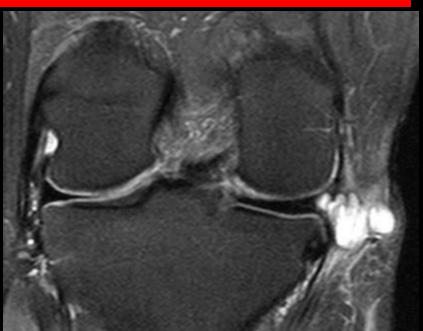

PTT tear

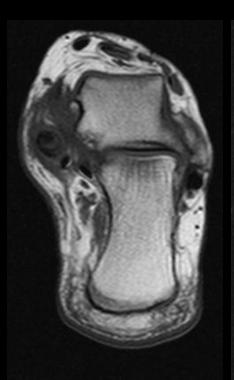

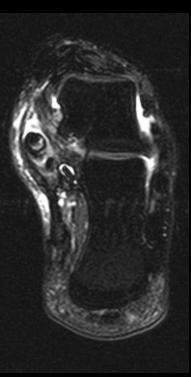

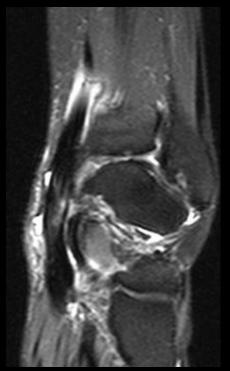

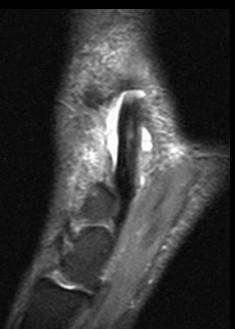

Patellar Dislocation

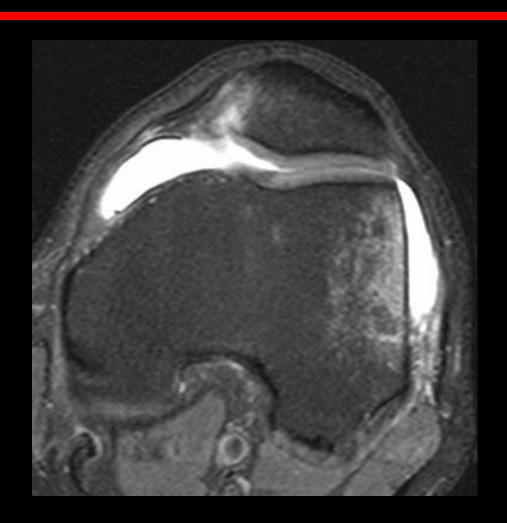

5.12.05

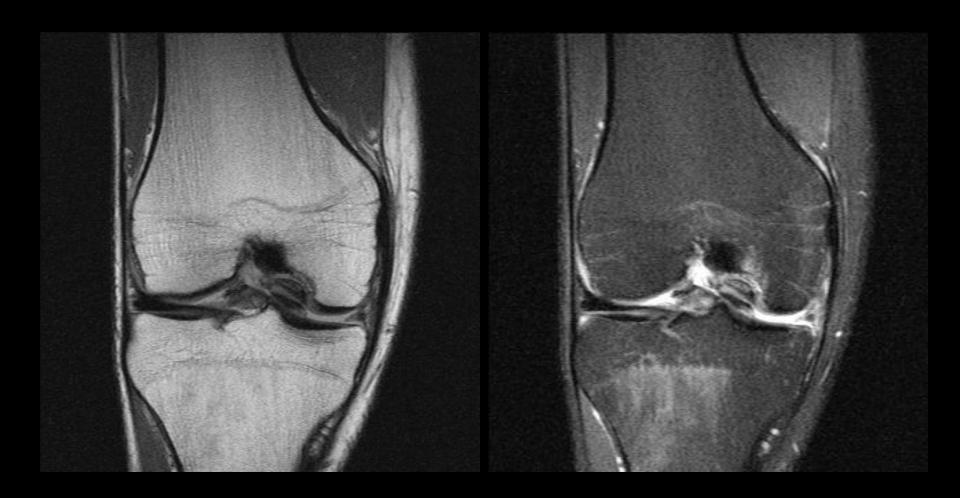

27 year old male had initial MRI done on 5/12/05 Then had ACL repair, ORIF of medial femoral condyle osteochondritis dessicans, and repair of bucket handle tear of medial meniscus

Could bucket handle tear cause OCD? Repaired bucket handle

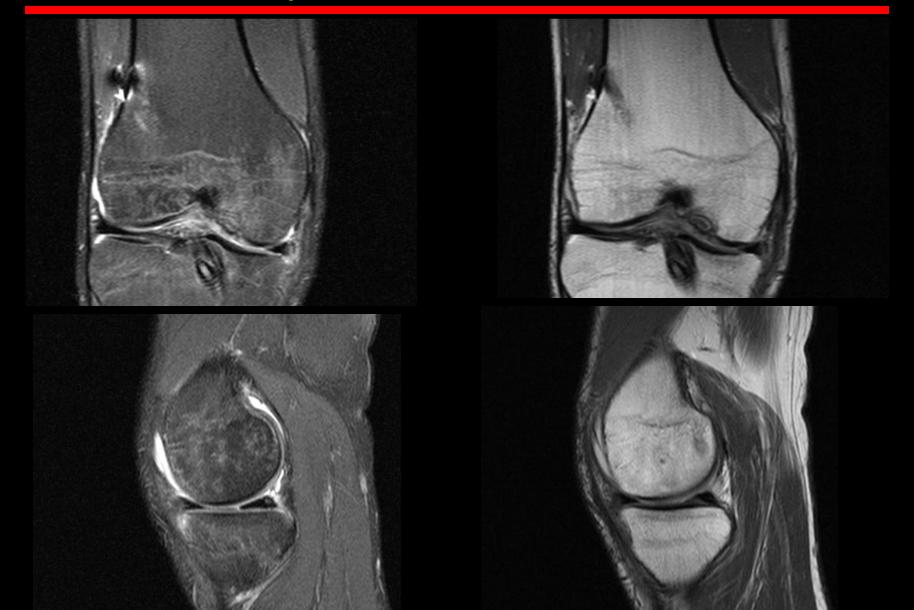

Insufficiency Fx S/P arthroscopy

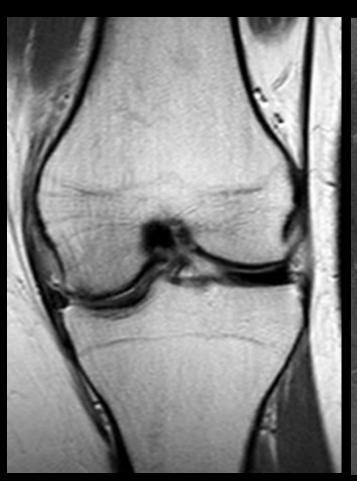

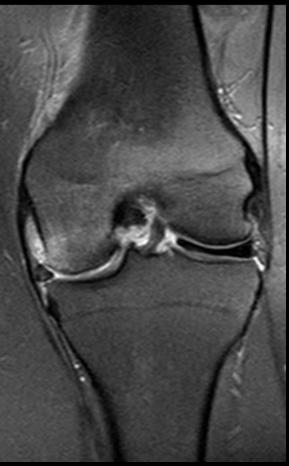

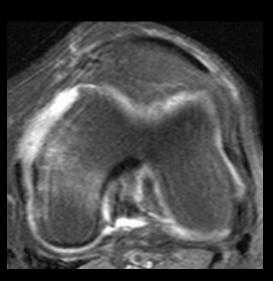

ACL Tear, ALRI, Posterolateral corner injury, and capsular rupture

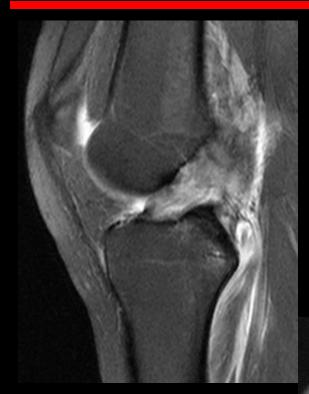

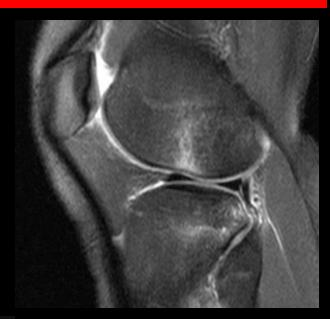

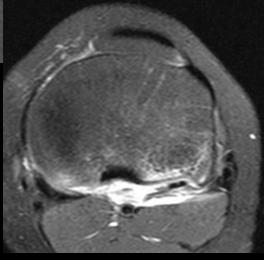

Perilabral Ganglion Cyst

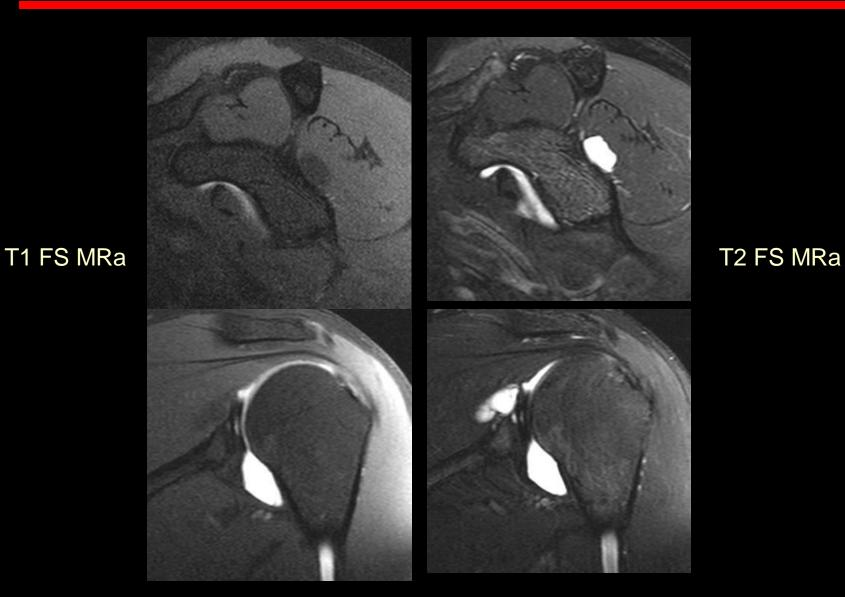

Enchondroma.

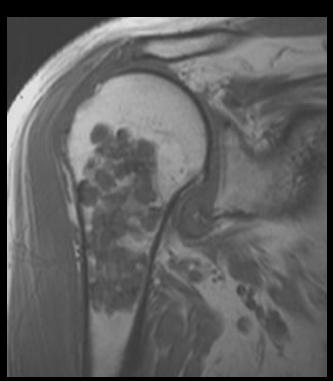

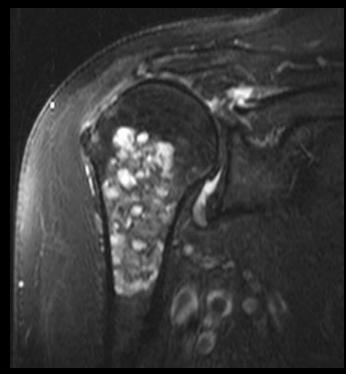

Prominent tubular opacities around popliteal artery ? Cystic adventitial disease of popliteal artery

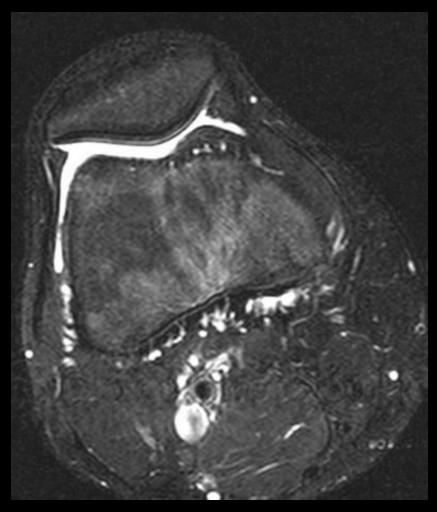

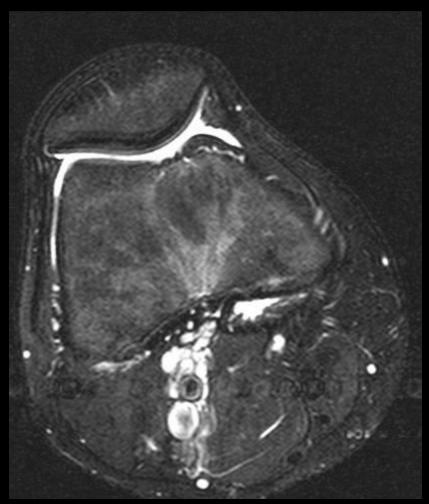

Tear, posteromedial bundle of PCL, intact ACL, kissing bone bruises

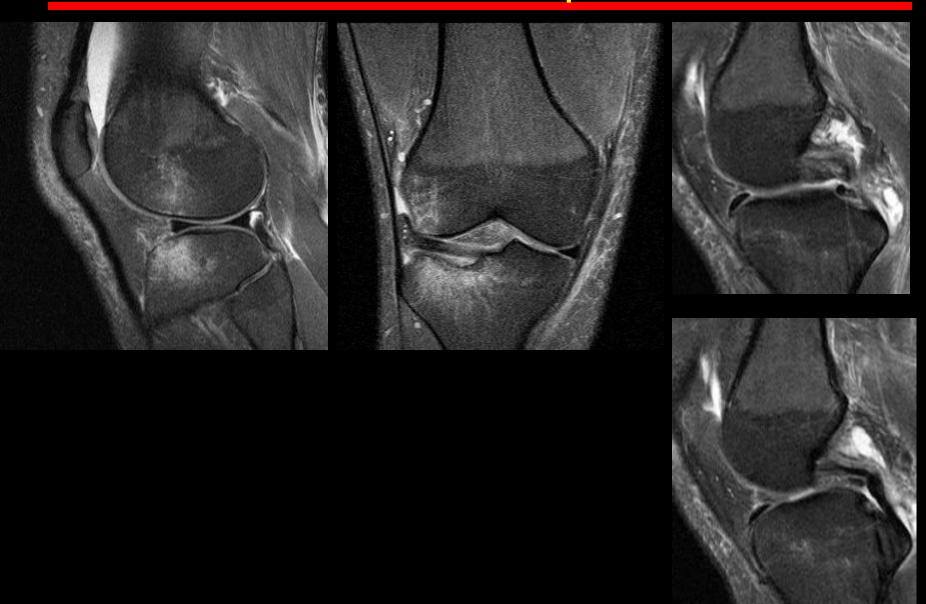

Greater tuberosity fracture with entrapped fat???

